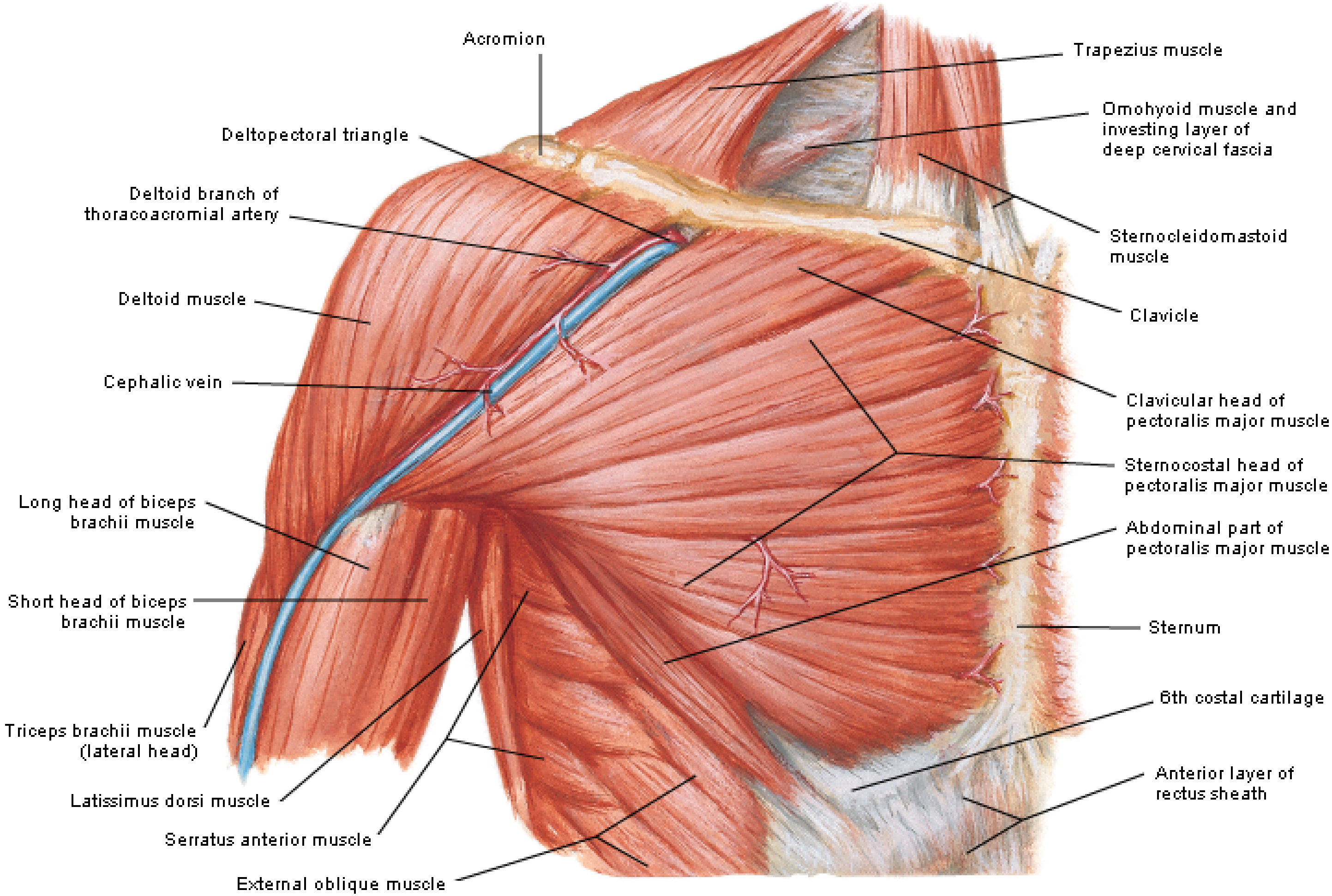
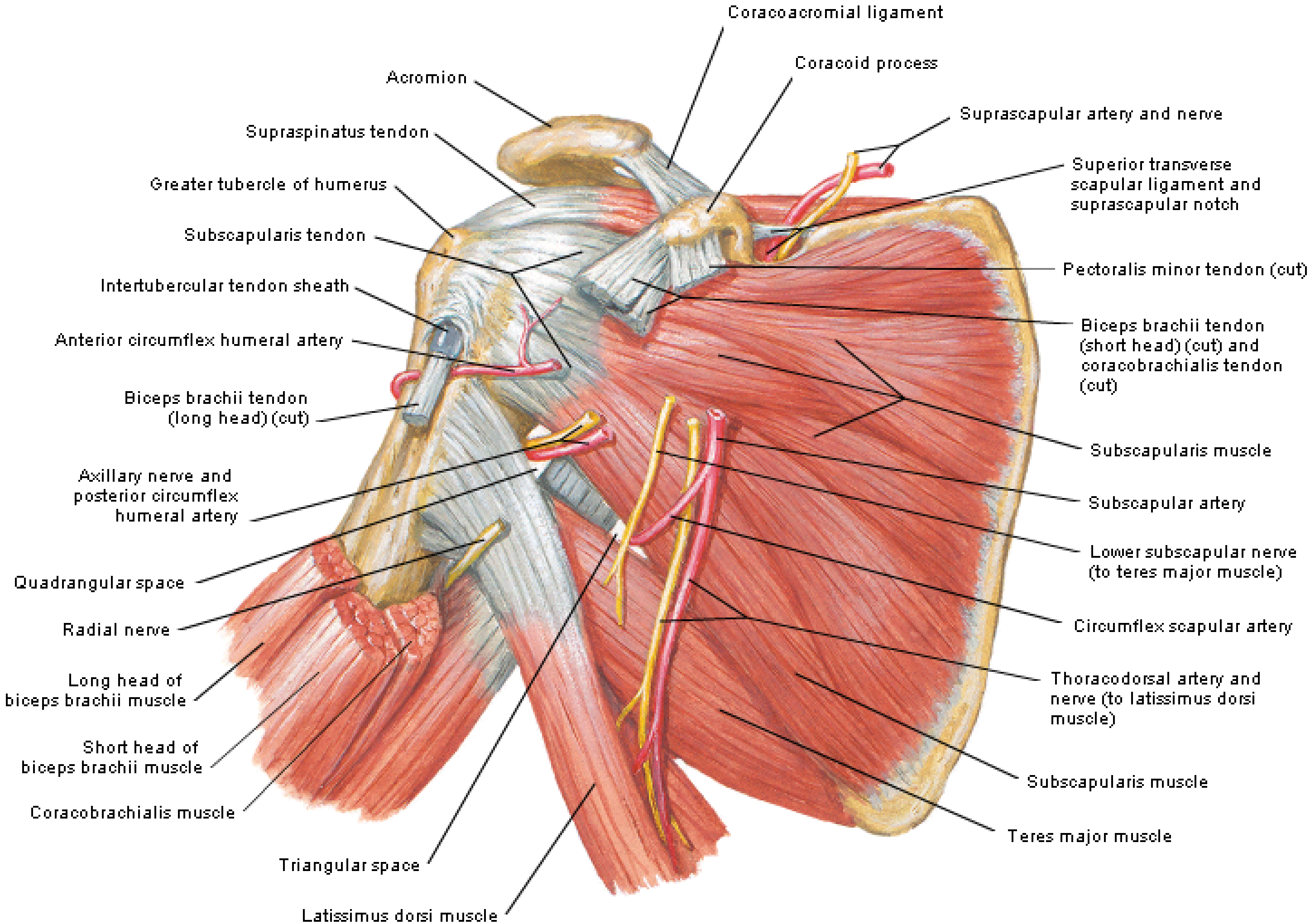
Muscles of Shoulder
Anterior View

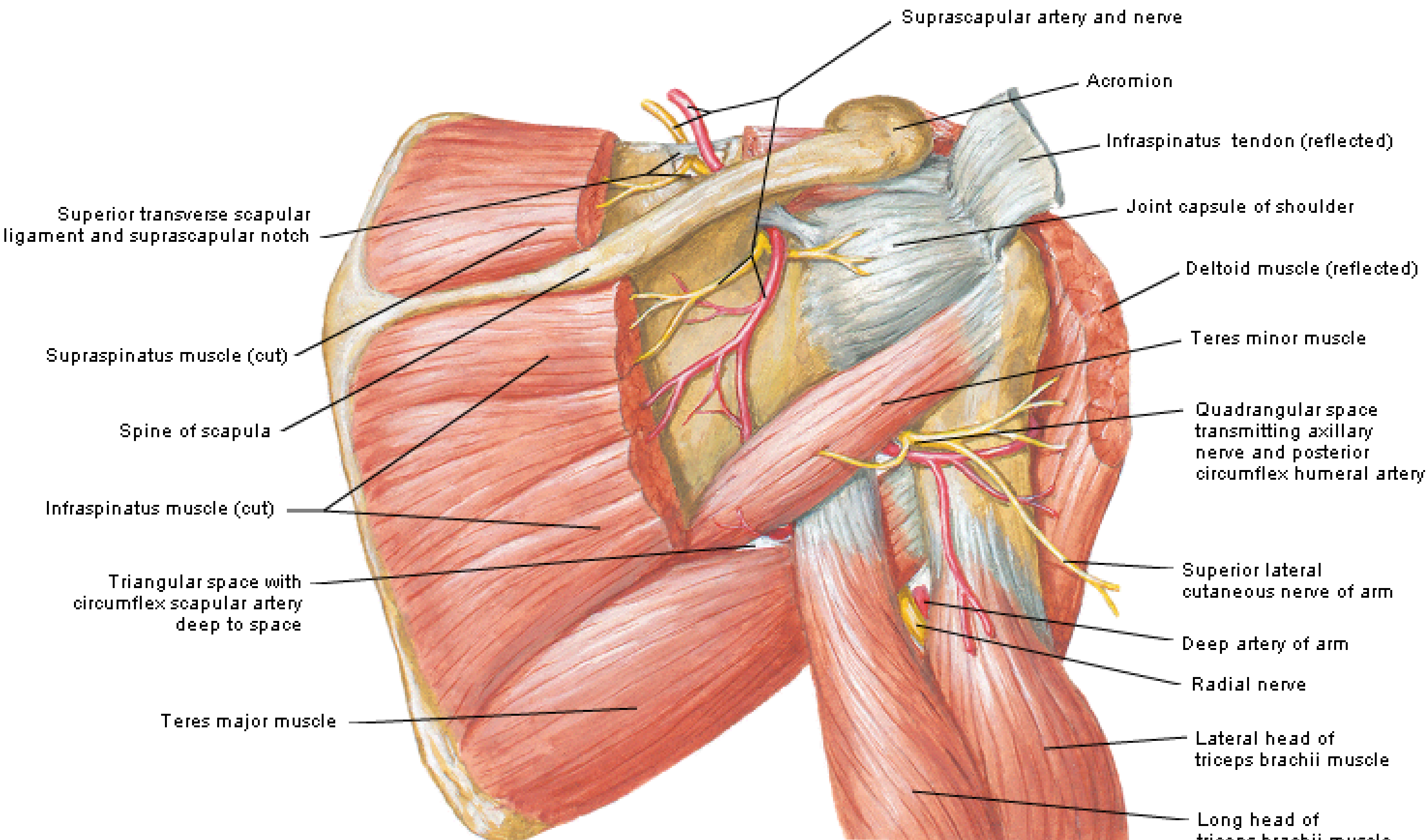


Scapulohumeral Dissection
Anterior View

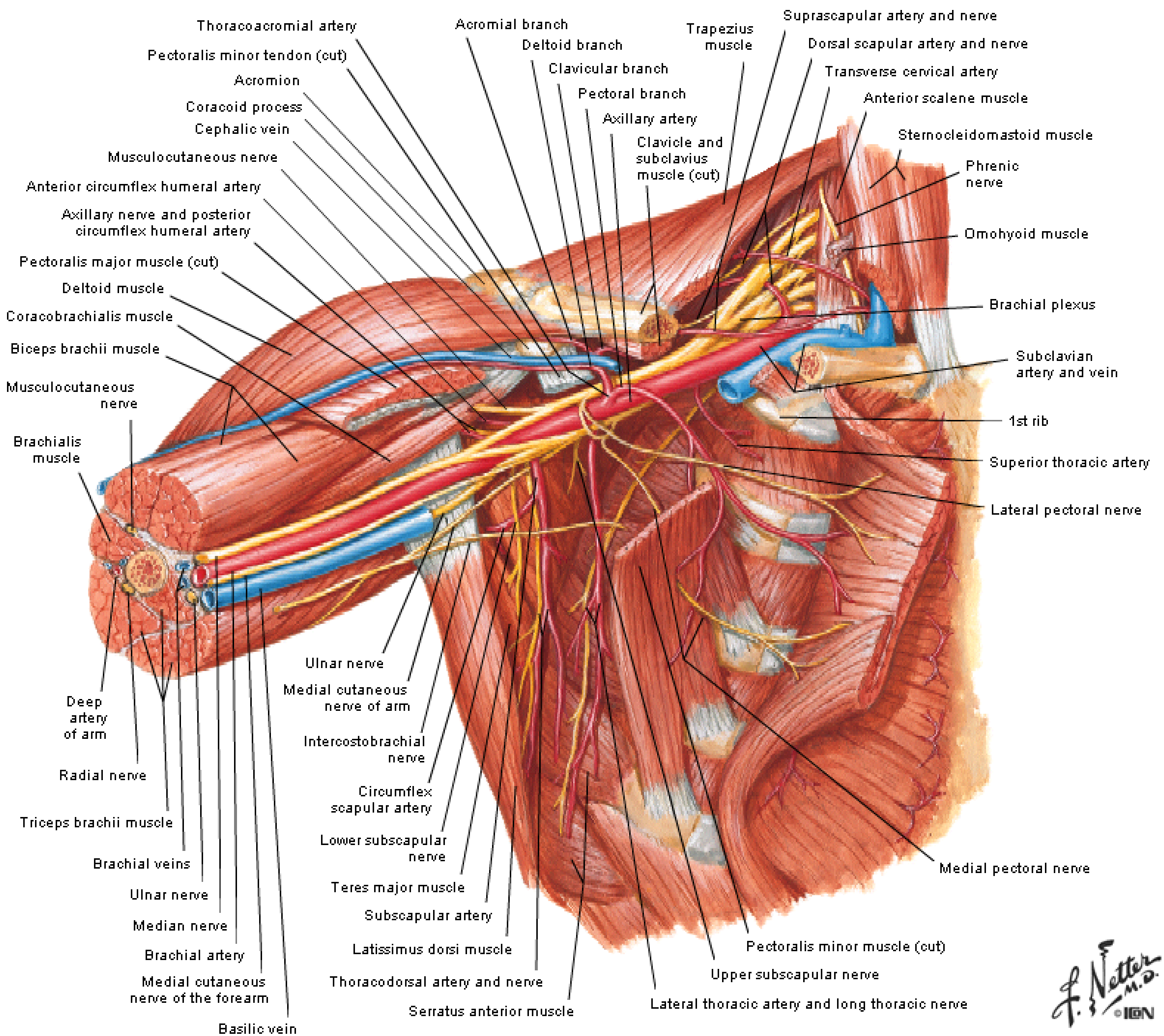


Scapulohumeral Dissection

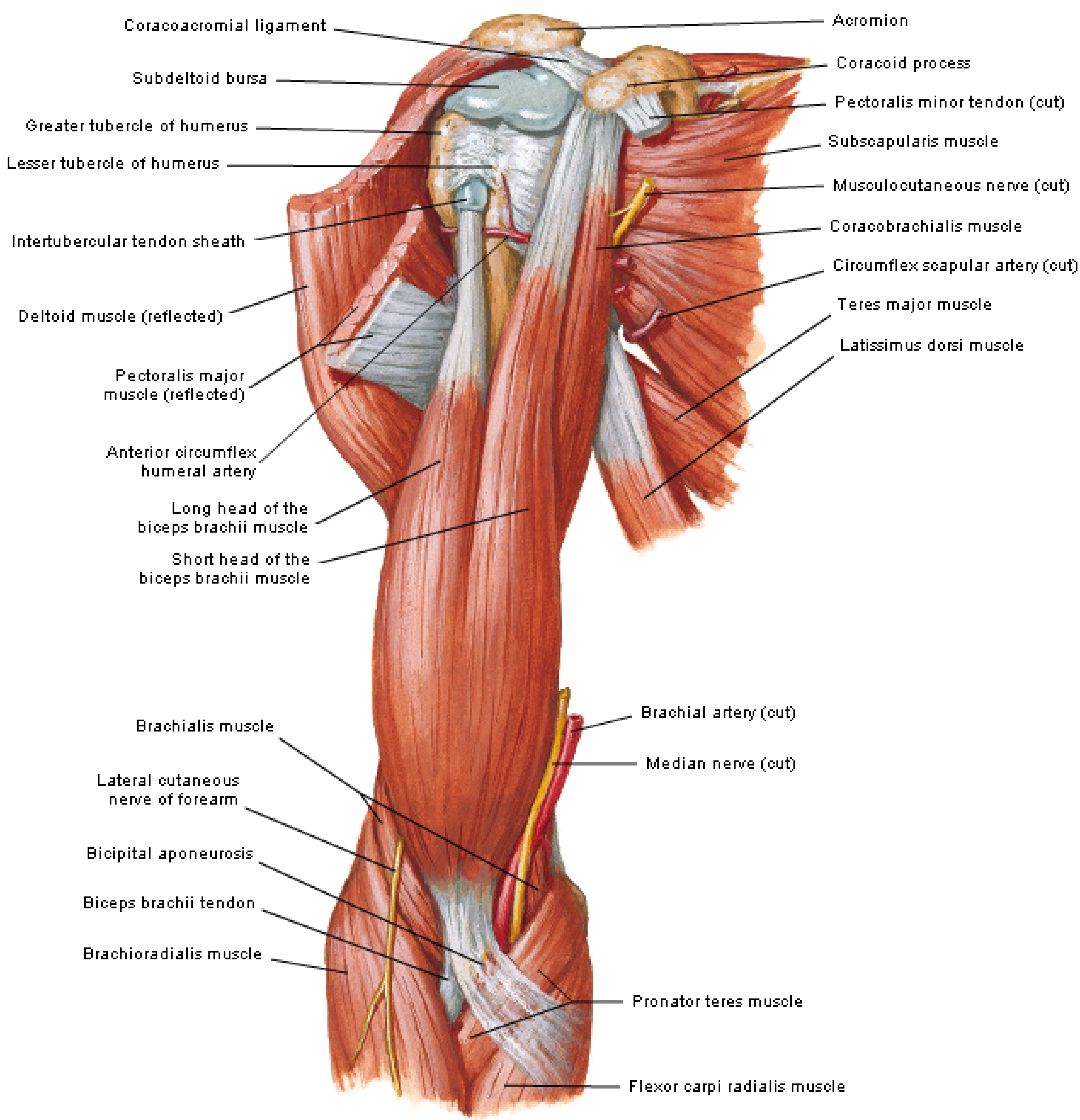
Posterior view



Axilla (Dissection): Anterior View

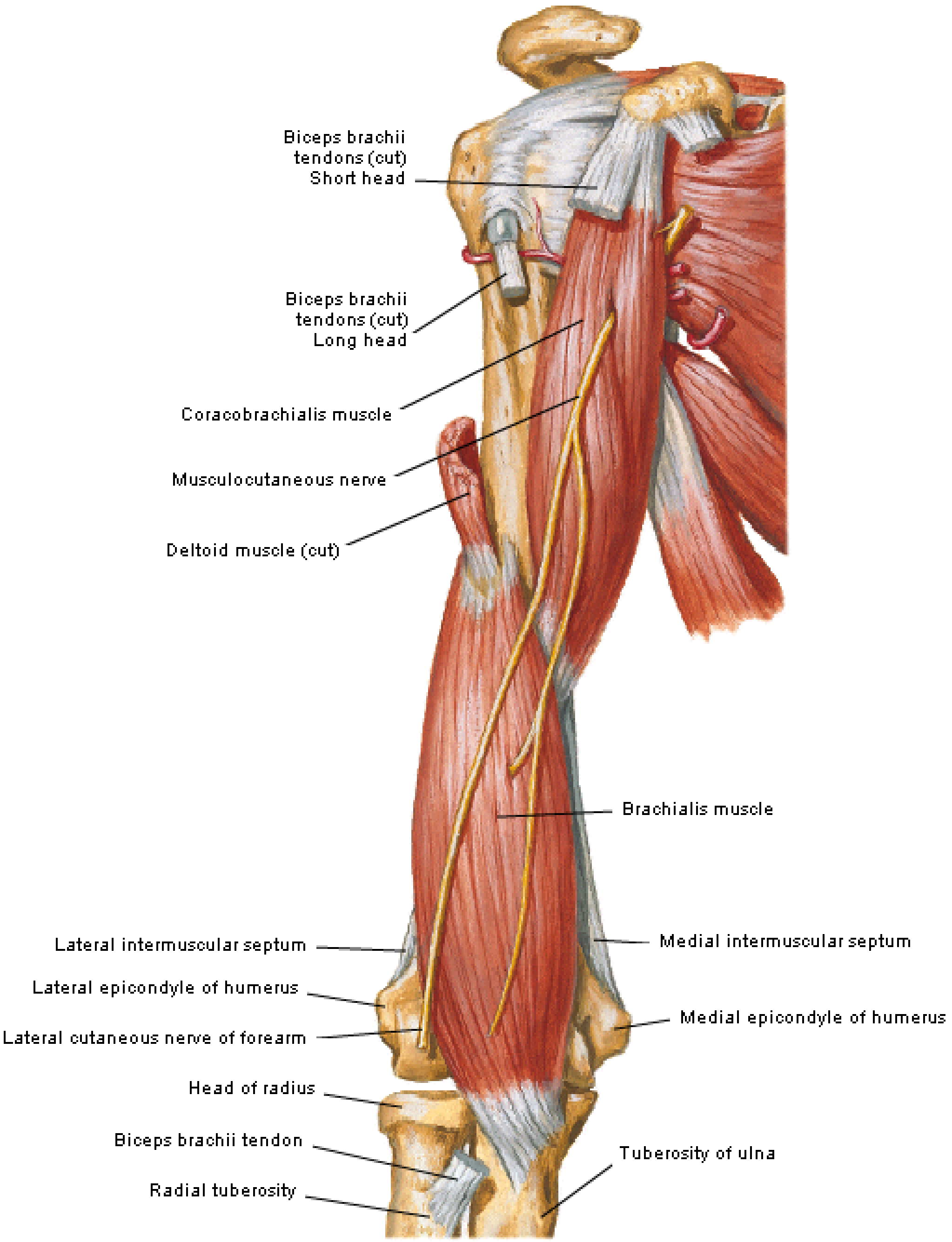


Muscles of Arm
Anterior View - Superficial Layer



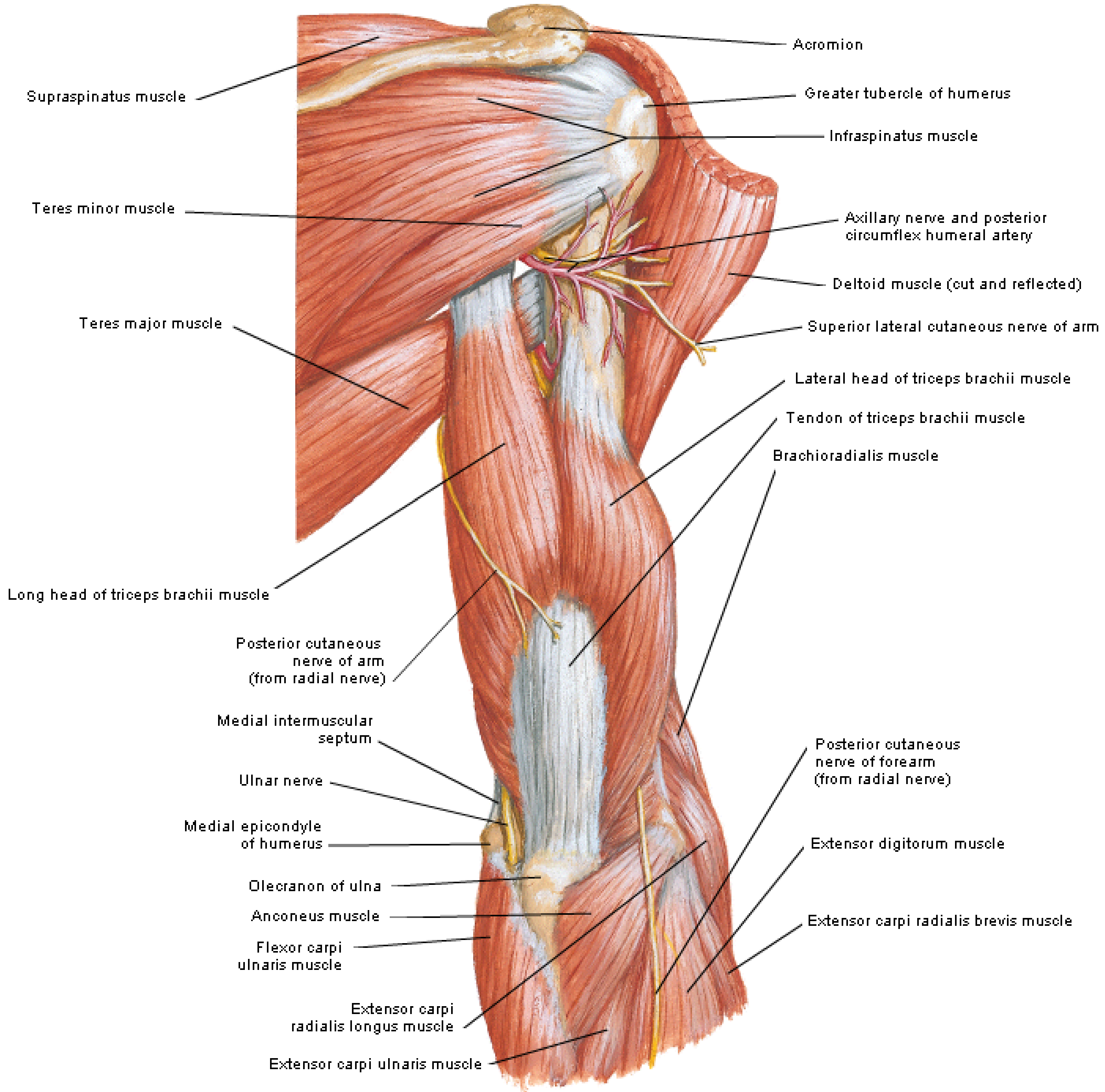
Muscles of Arm

Anterior View - Deep Layer



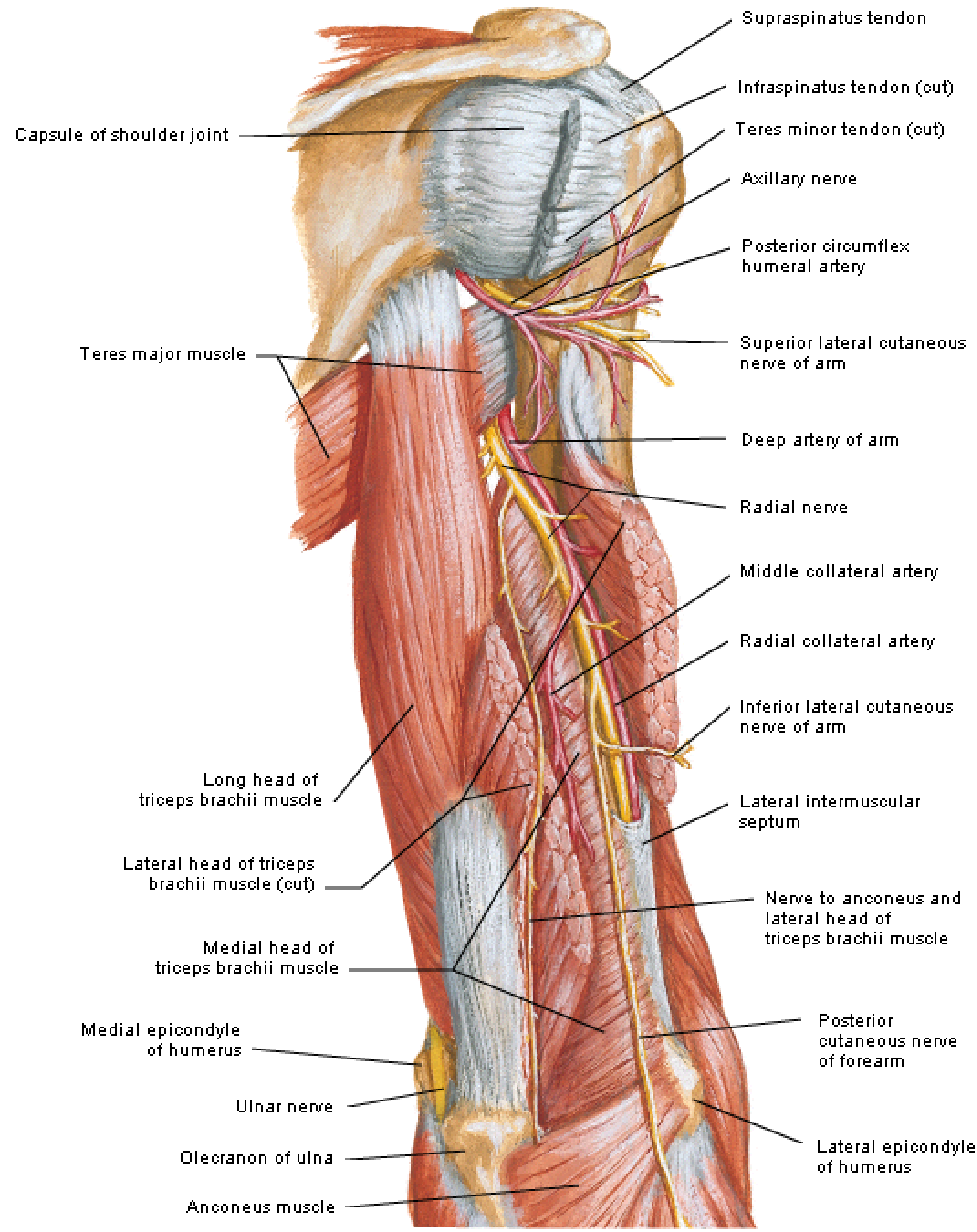
Muscles of Arm

Posterior View - Superficial layer

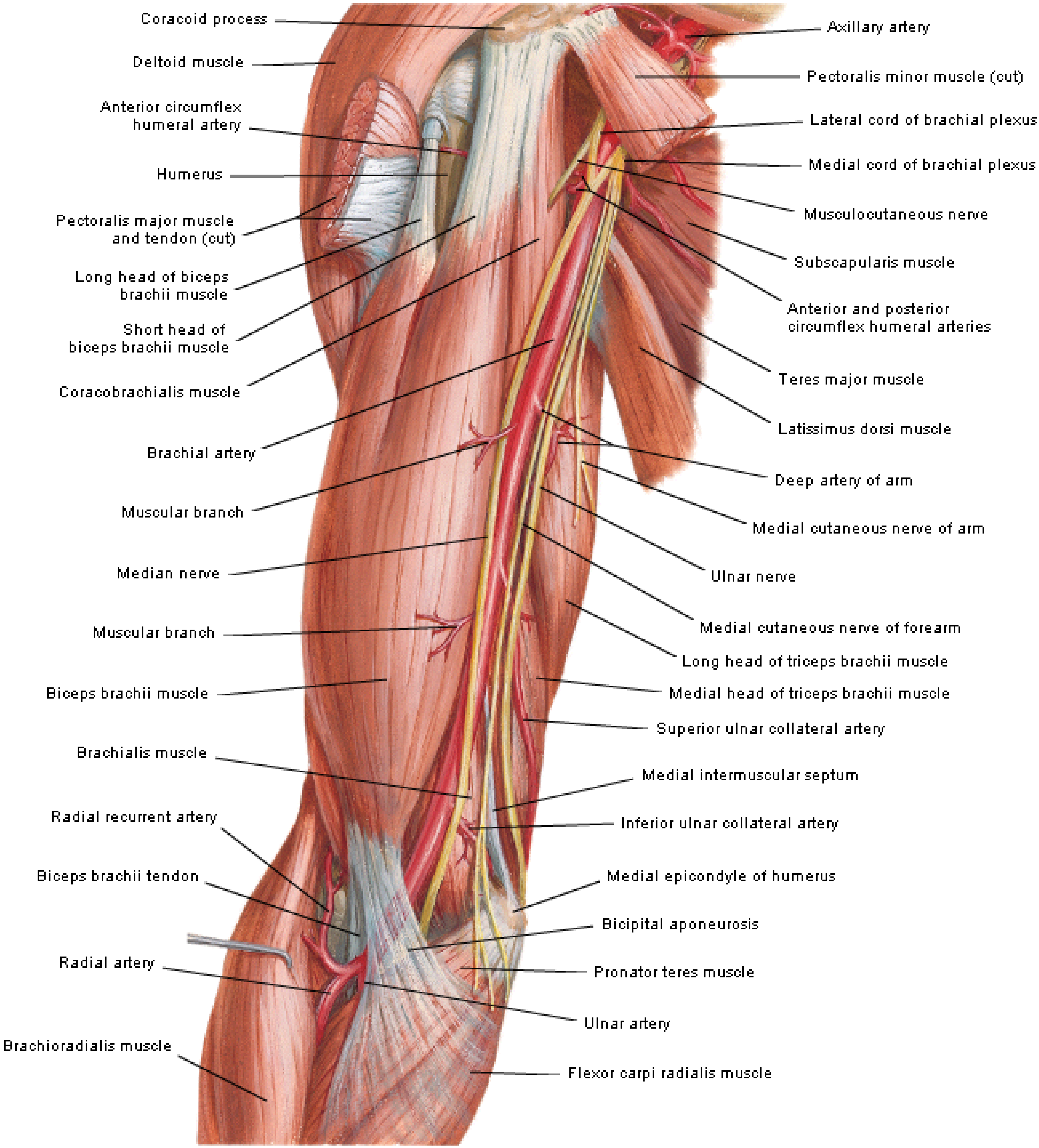


Muscles of Arm

Posterior View - Deep Layer

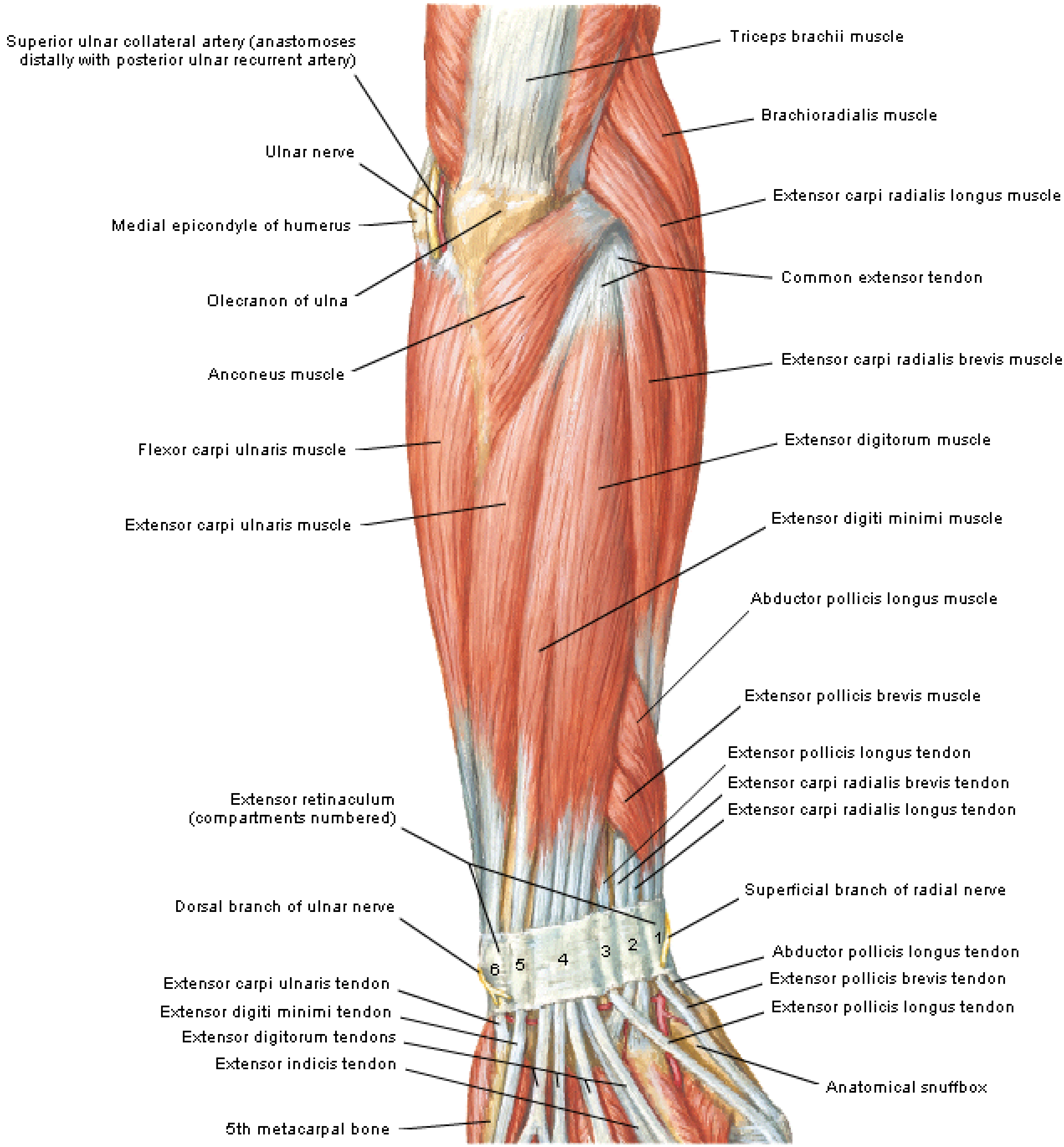


Brachial Artery In Situ

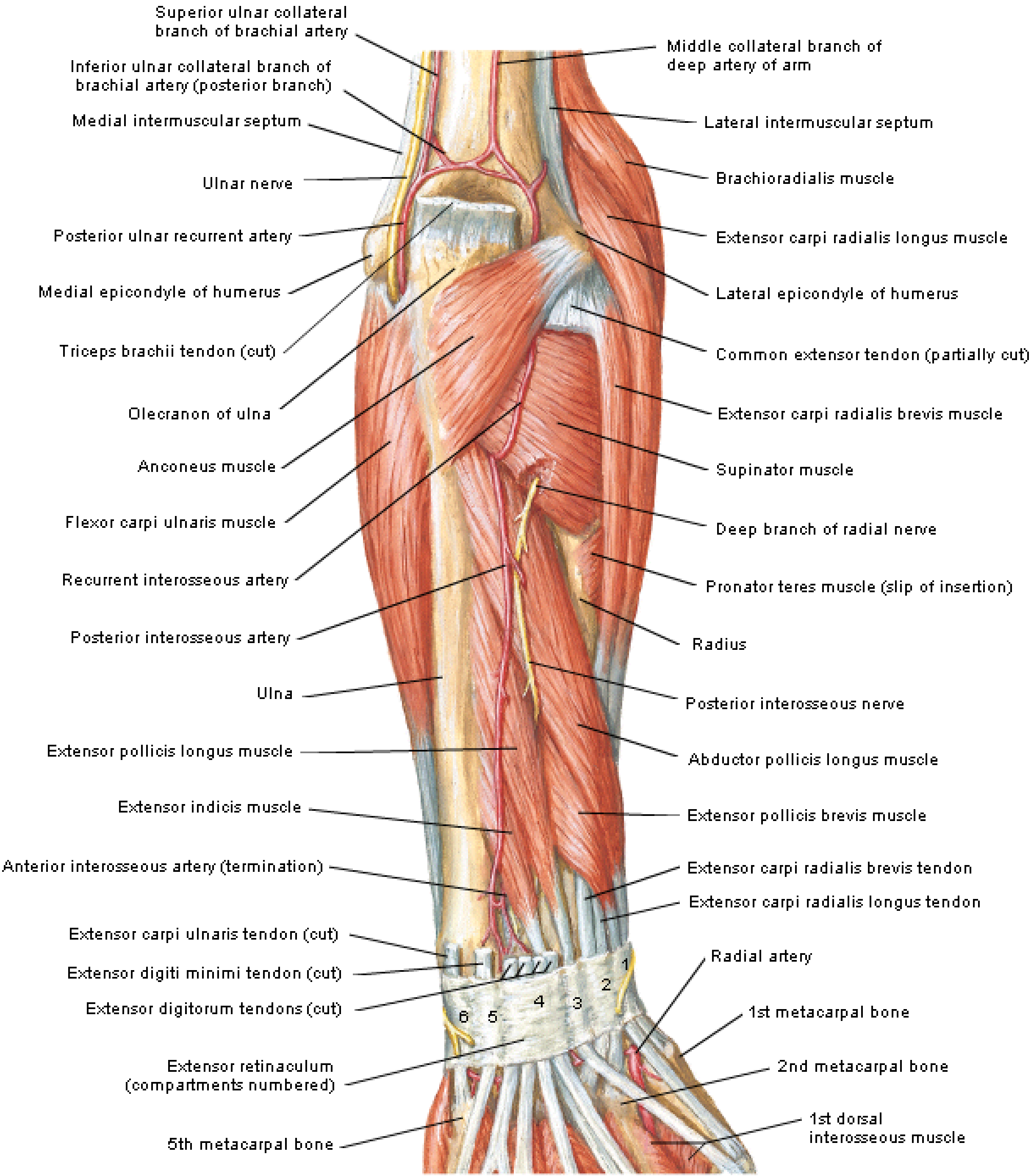


Muscles of Forearm (Superficial Layer)

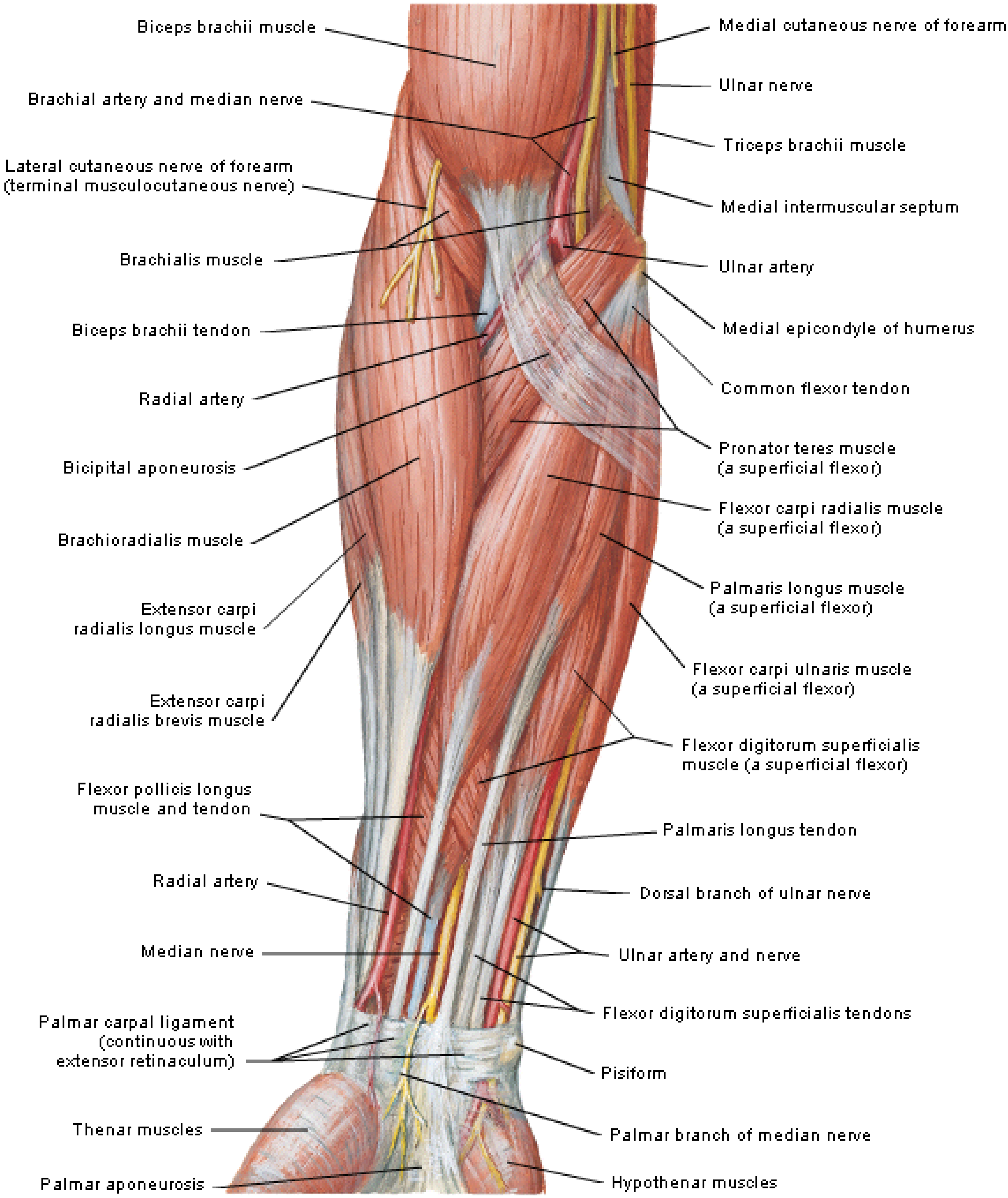
Posterior View



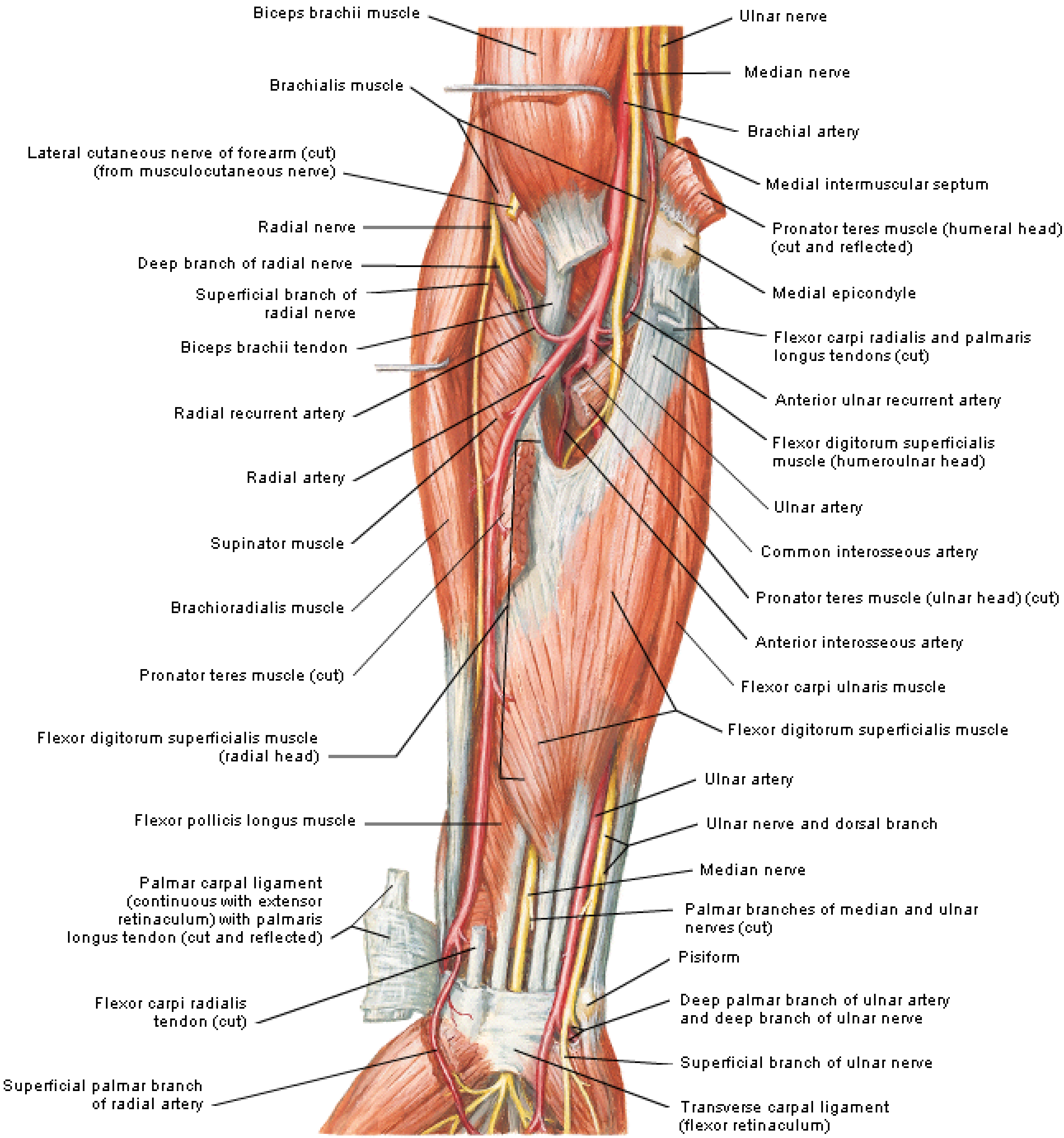
Muscles of Forearm (Deep Layer): Posterior View



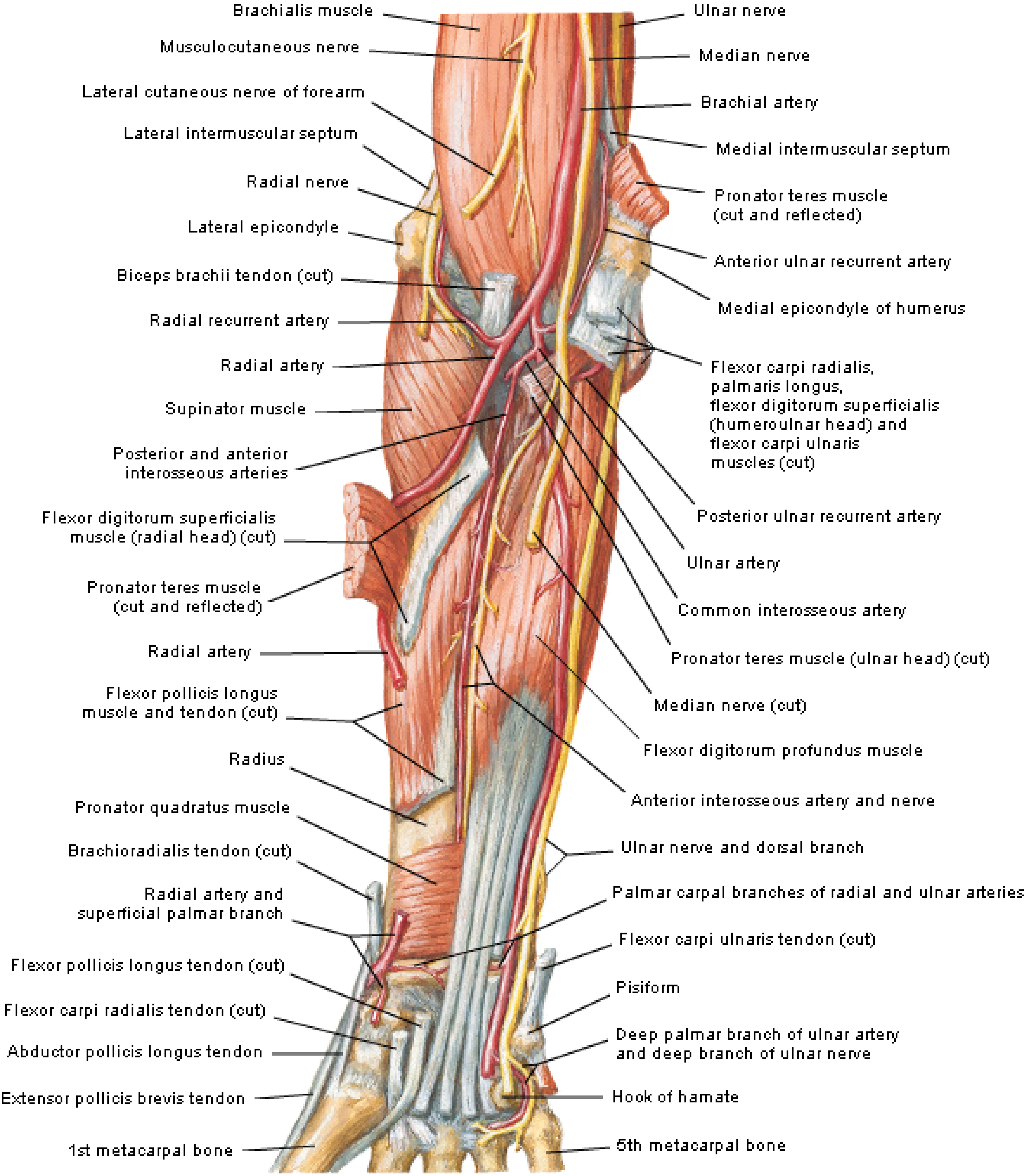
Muscles of Forearm (Superficial Layer): Anterior View



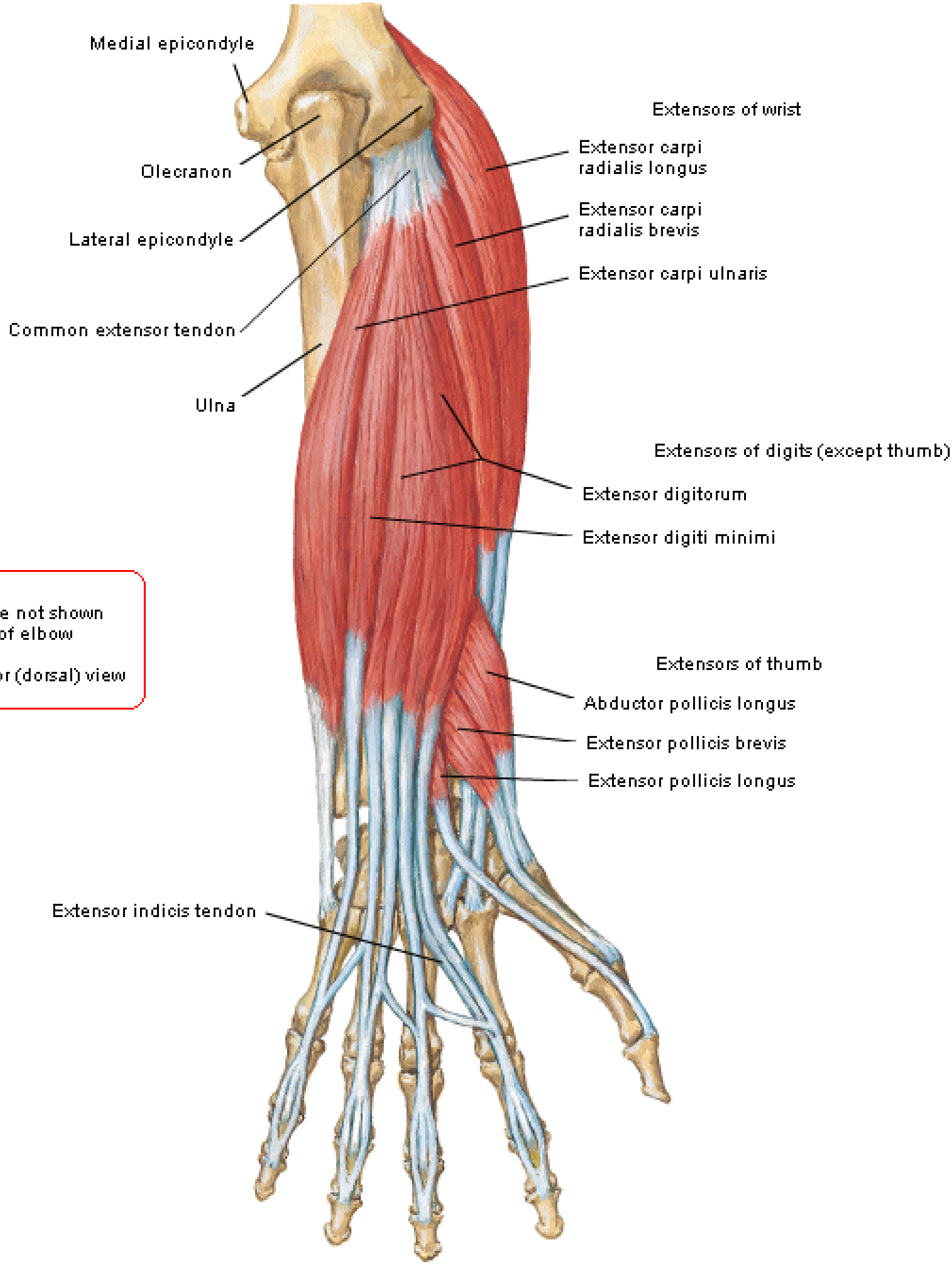
Muscles of Forearm (Intermediate Layer): Anterior View



Muscles of Forearm (Deep Layer): Anterior View



Individual Muscles of Forearm
Extensors of Wrist and Digits

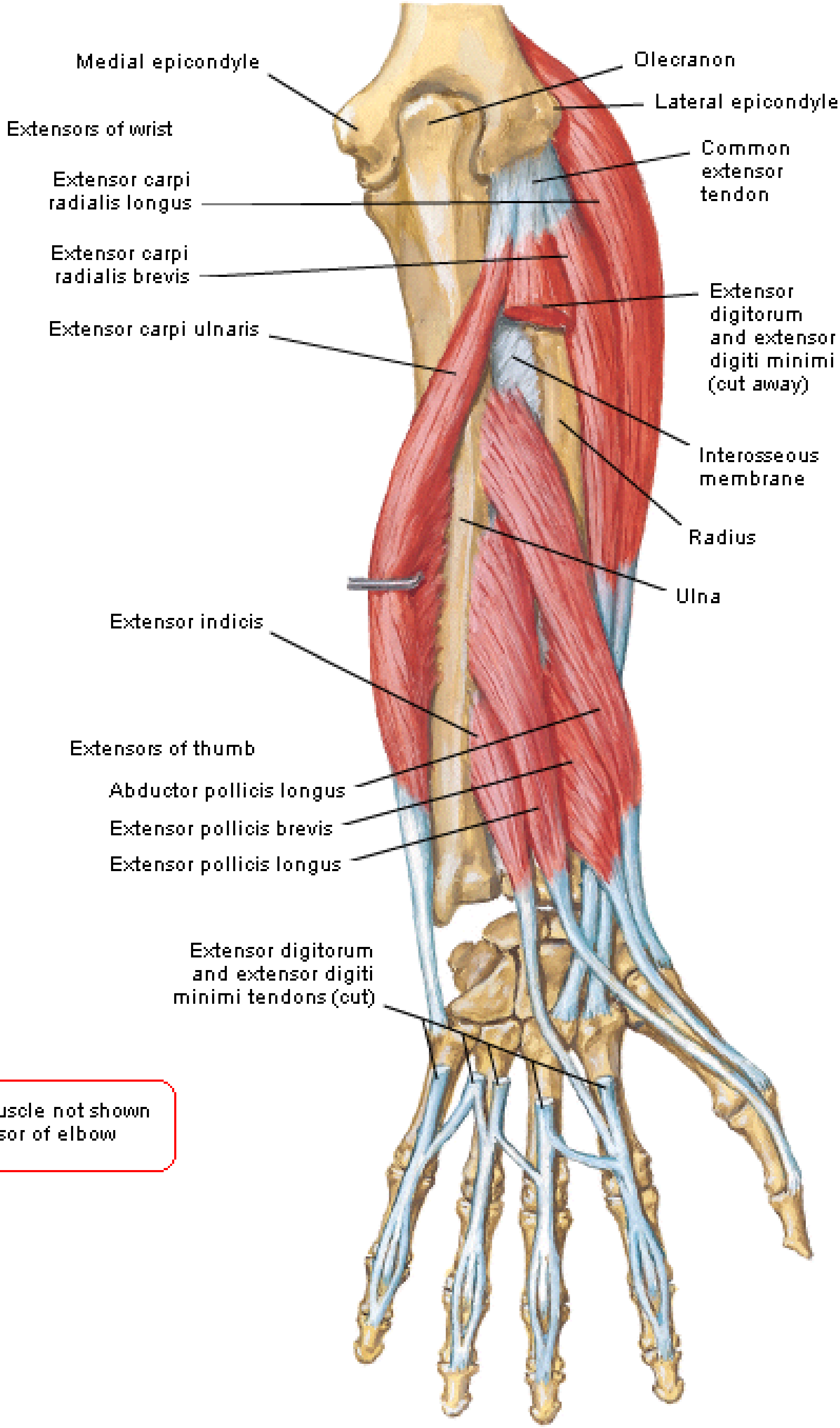


Note: Anconeus muscle not shown because it is extensor of elbow

Right forearm: posterior (dorsal) view

Individual Muscles of Forearm

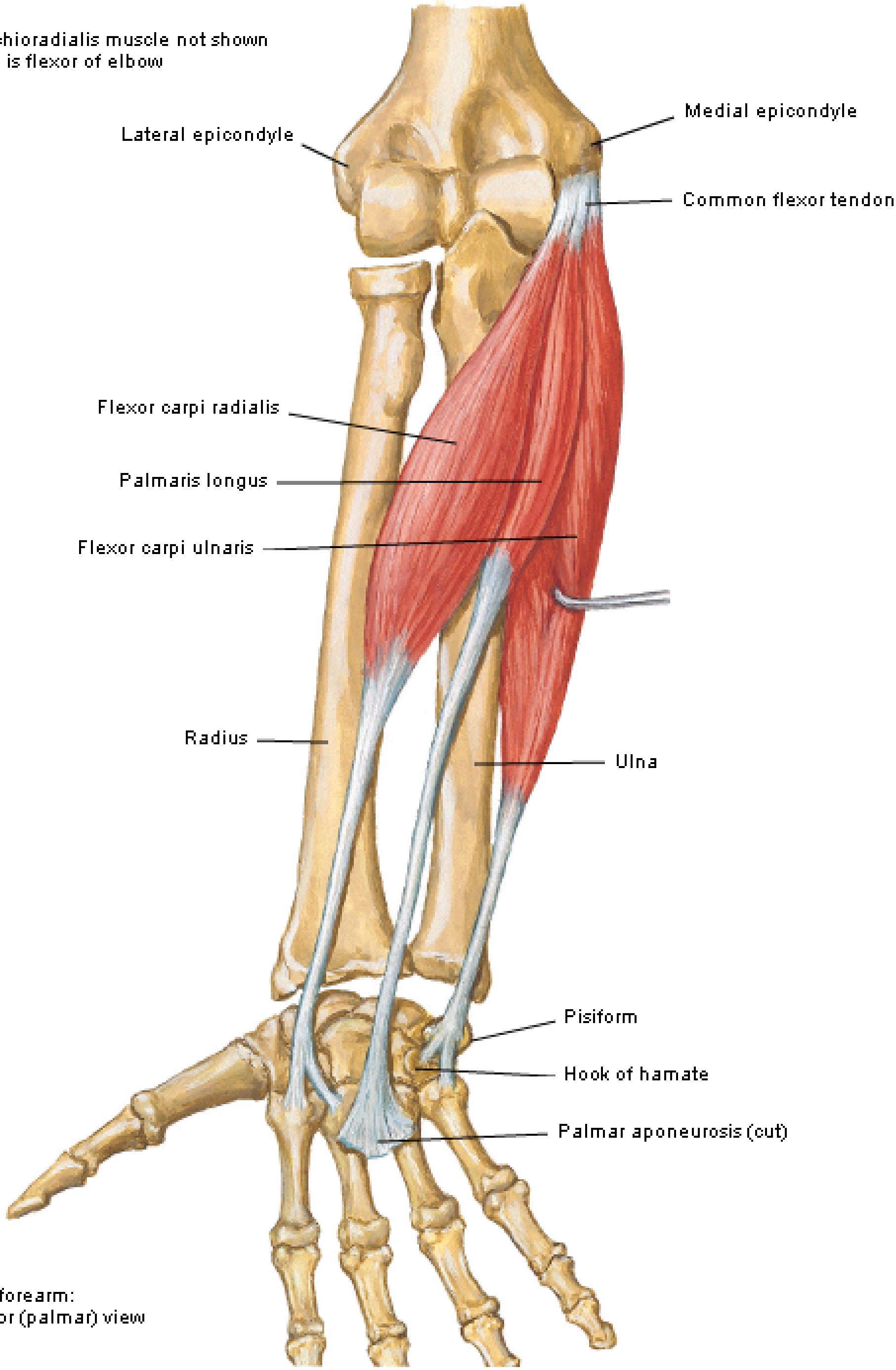
Extensors of Wrist and Digits (Dorsal View)



Note: Anconeus muscle not shown because it is extensor of elbow

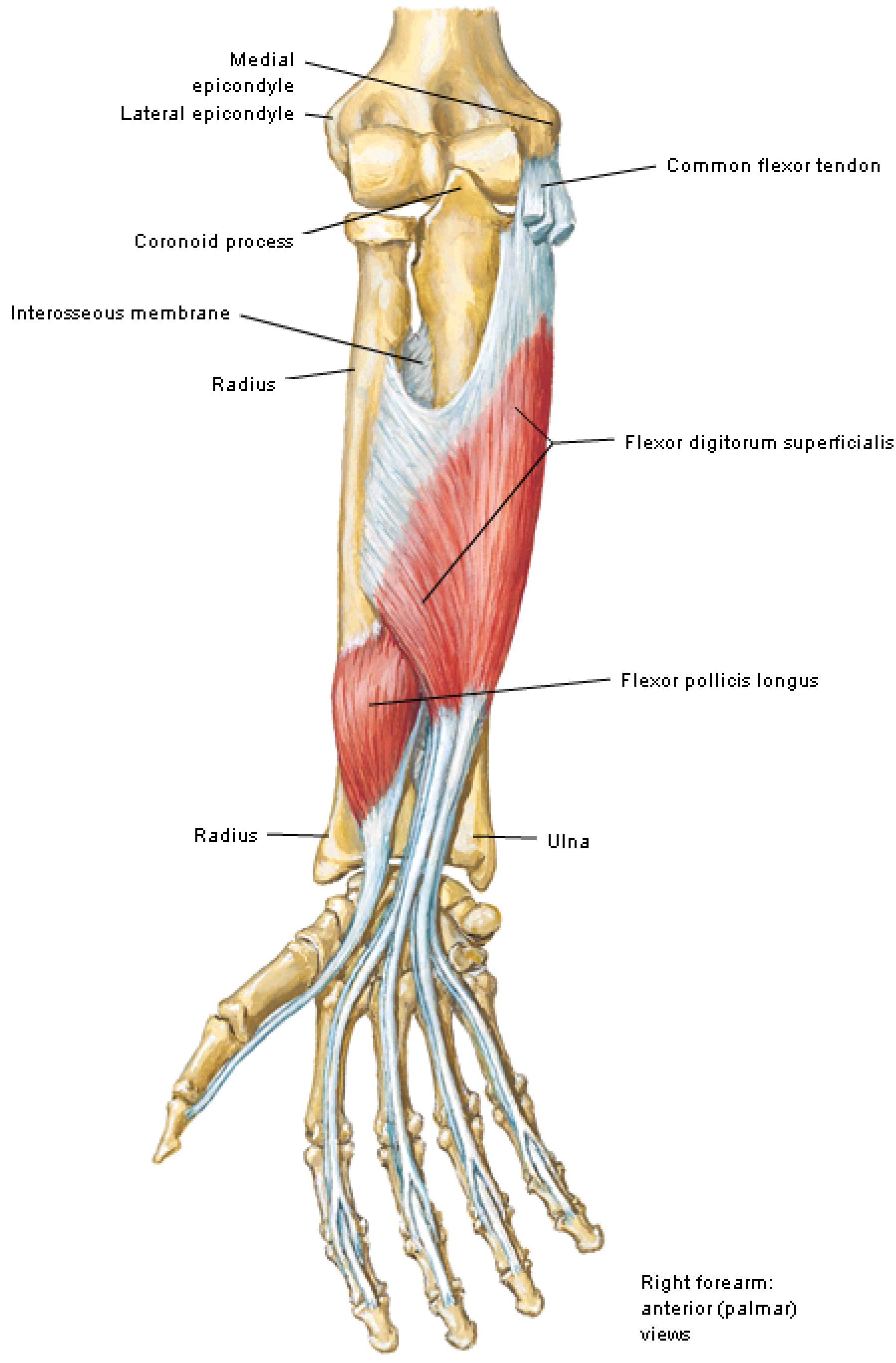
Individual Muscles of Forearm: Flexors of Wrist

Note: Brachioradialis muscle not shown
because it is flexor of elbow



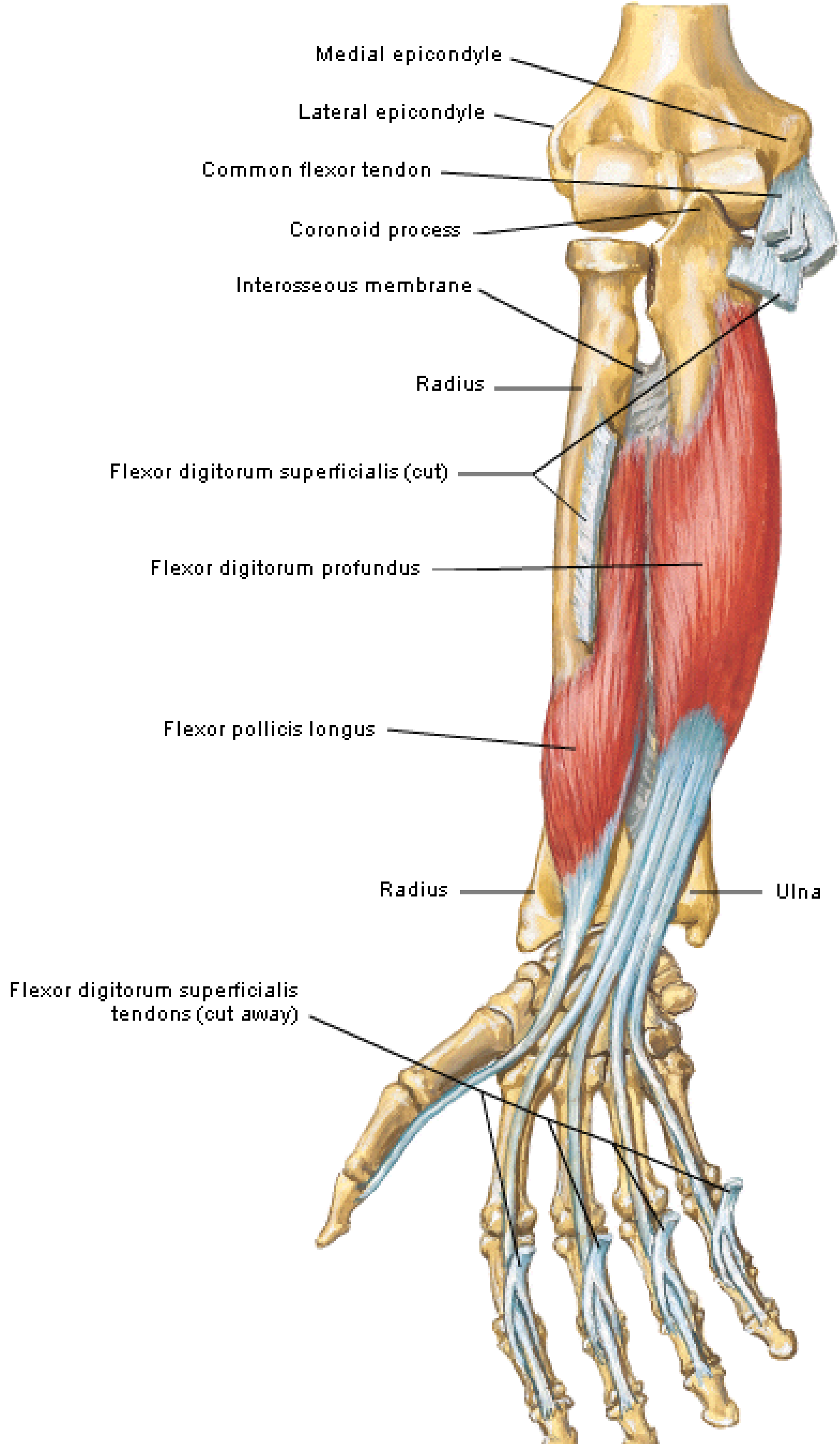
Right forearm:
anterior (palmar) view

Individual Muscles of Forearm
Flexors of Digits (Anterior View)

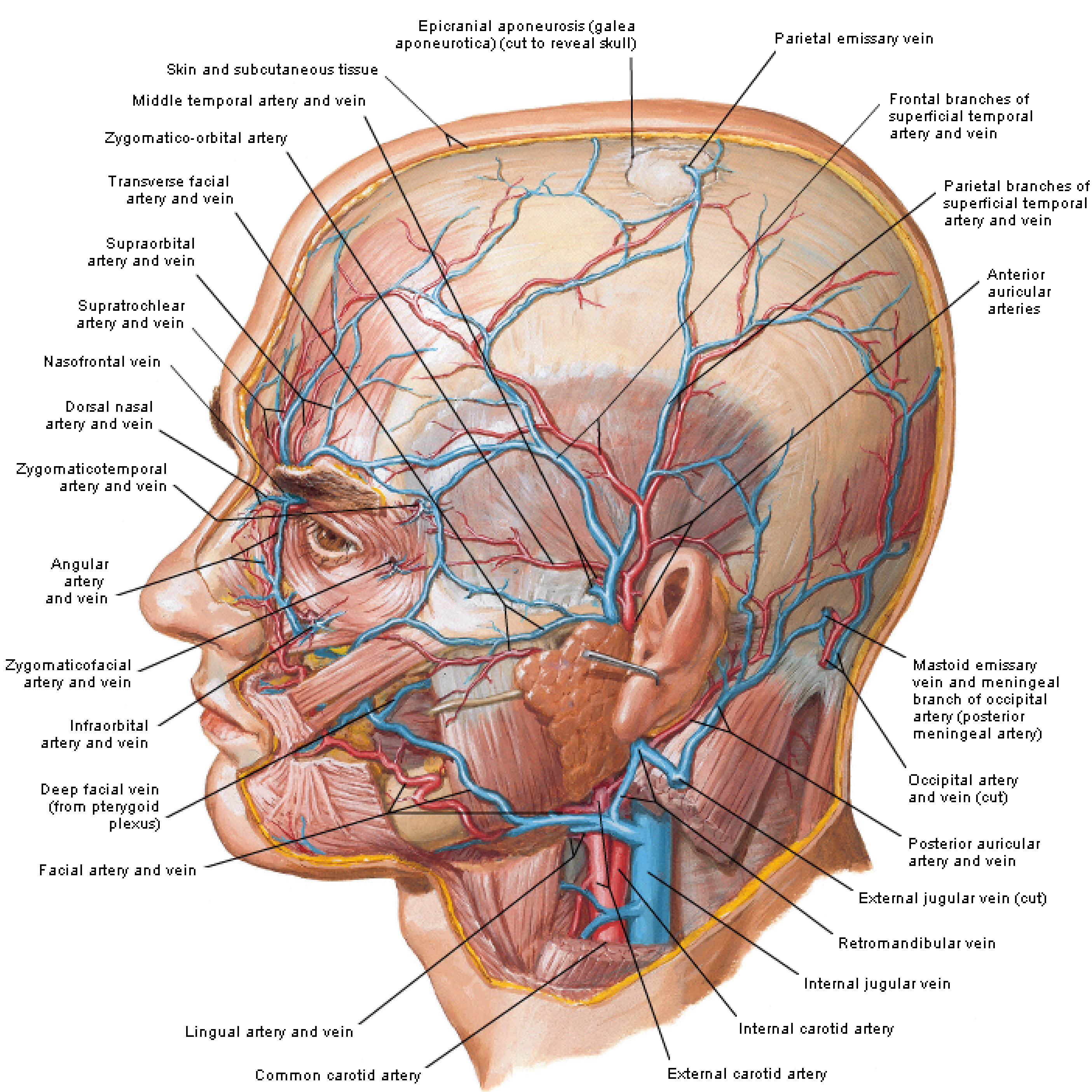


Individual Muscles of Forearm

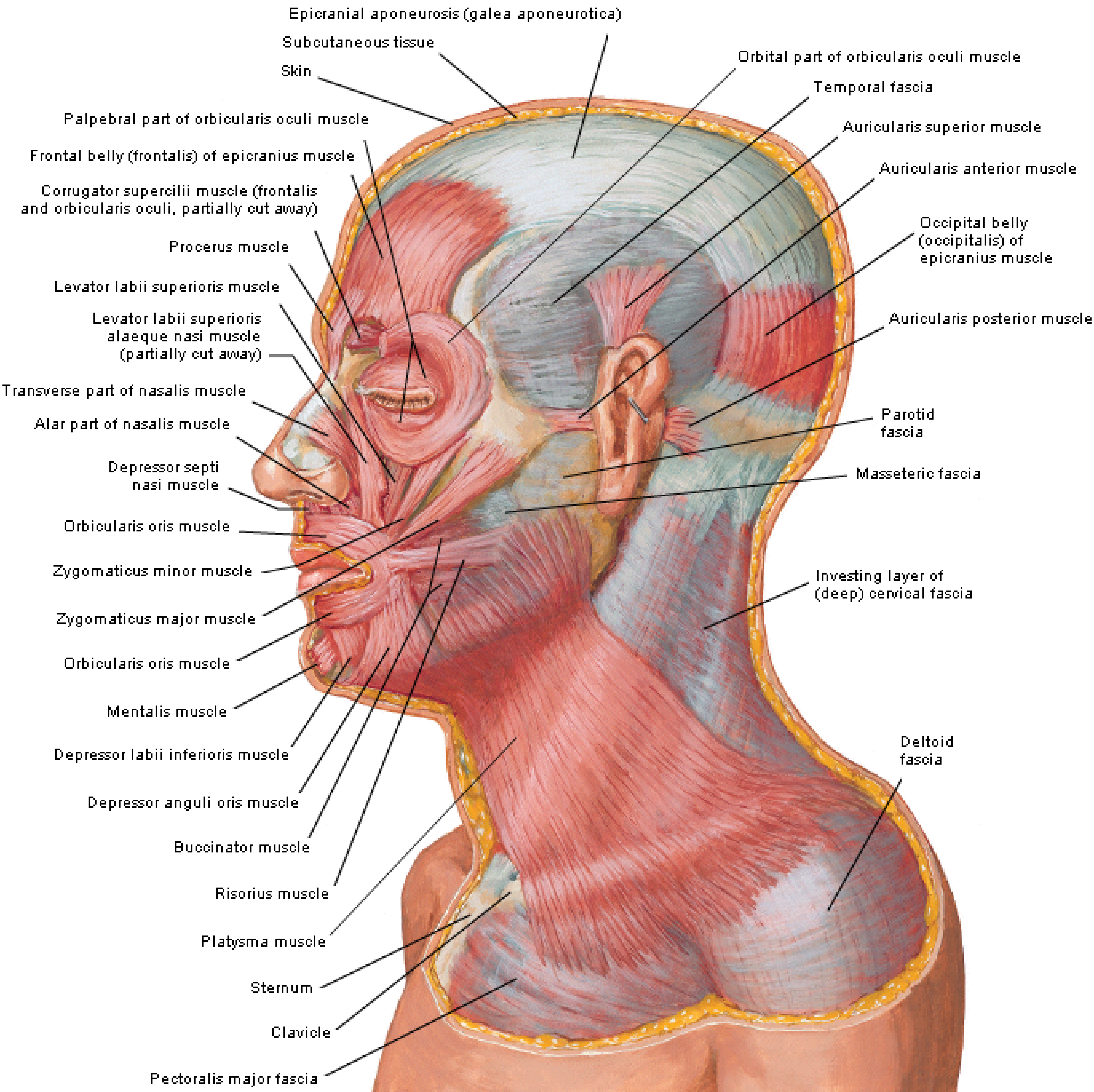
Flexors of Digits (Anterior View)



Superficial Arteries and Veins of Face and Scalp

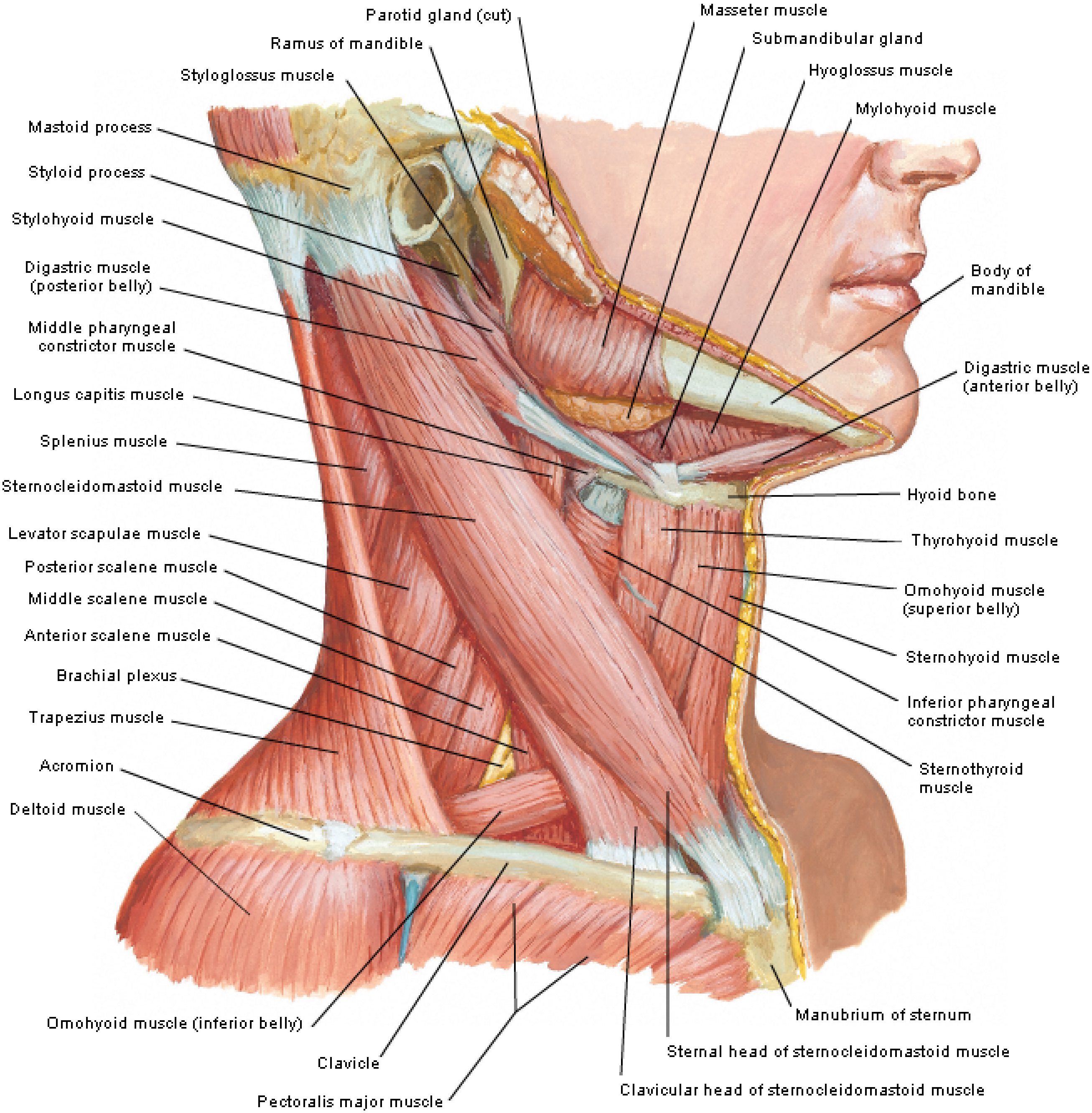


Muscles of Facial Expression: Lateral View

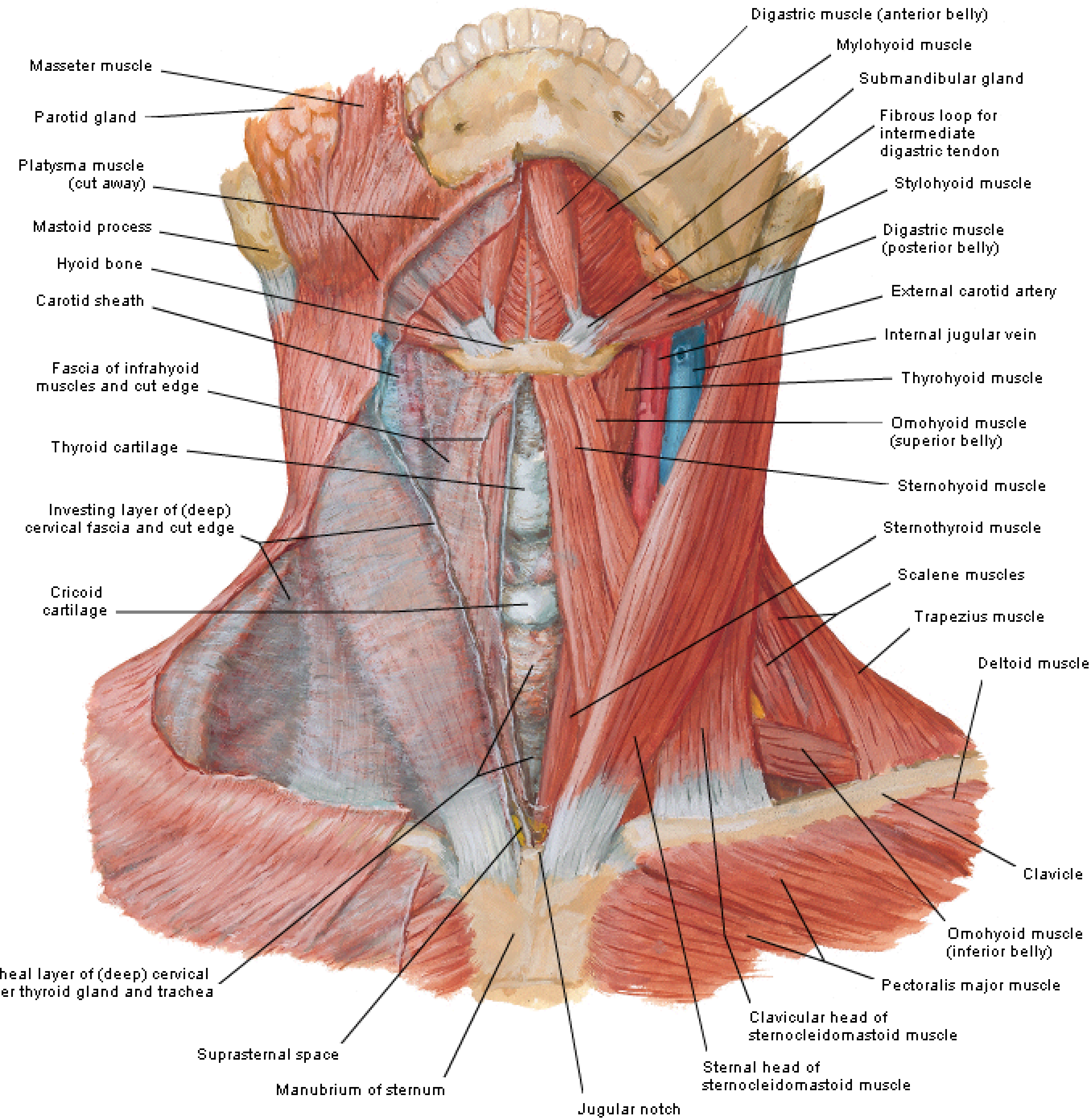


Muscles of Neck

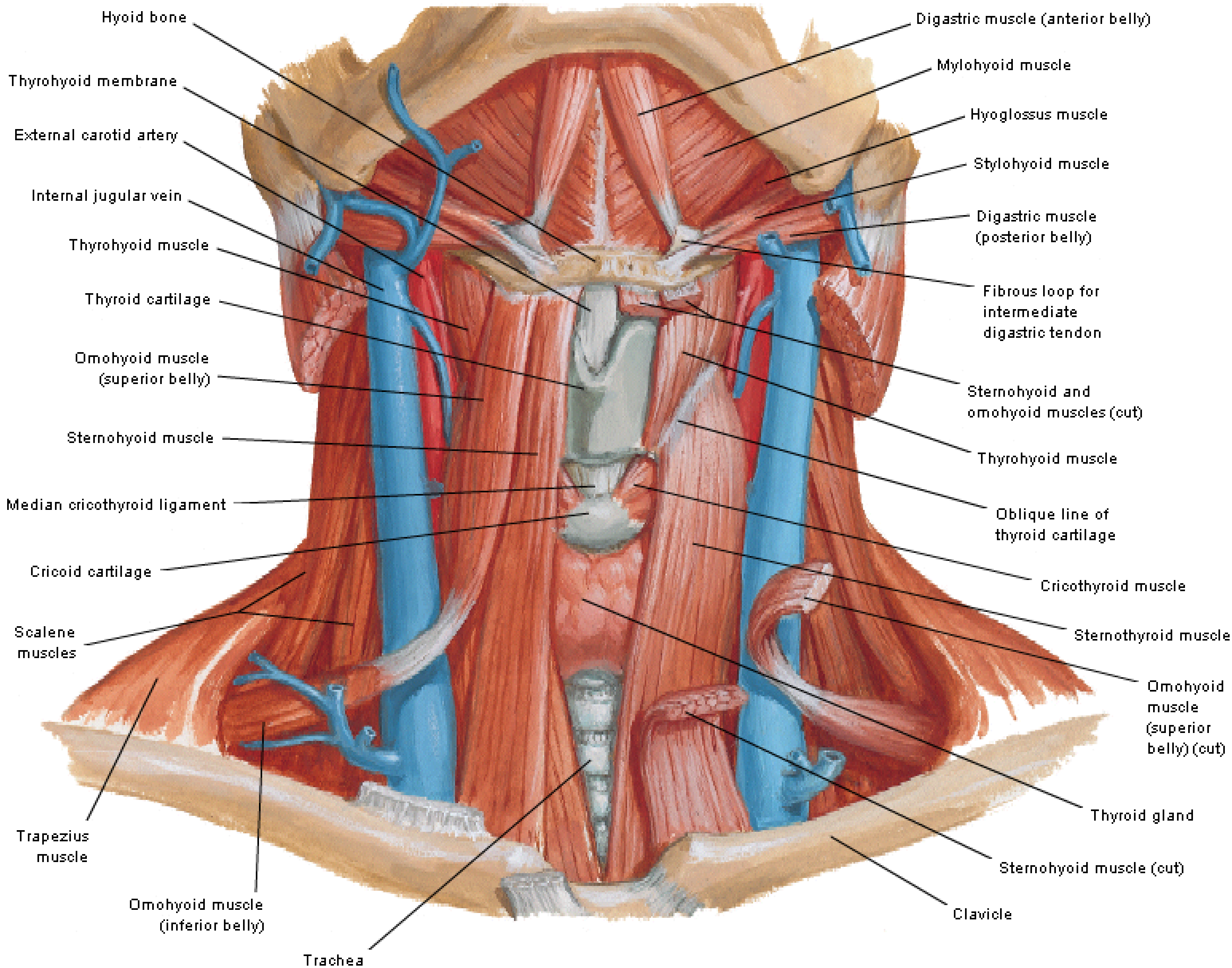
Lateral View



Muscles of Neck: Anterior View

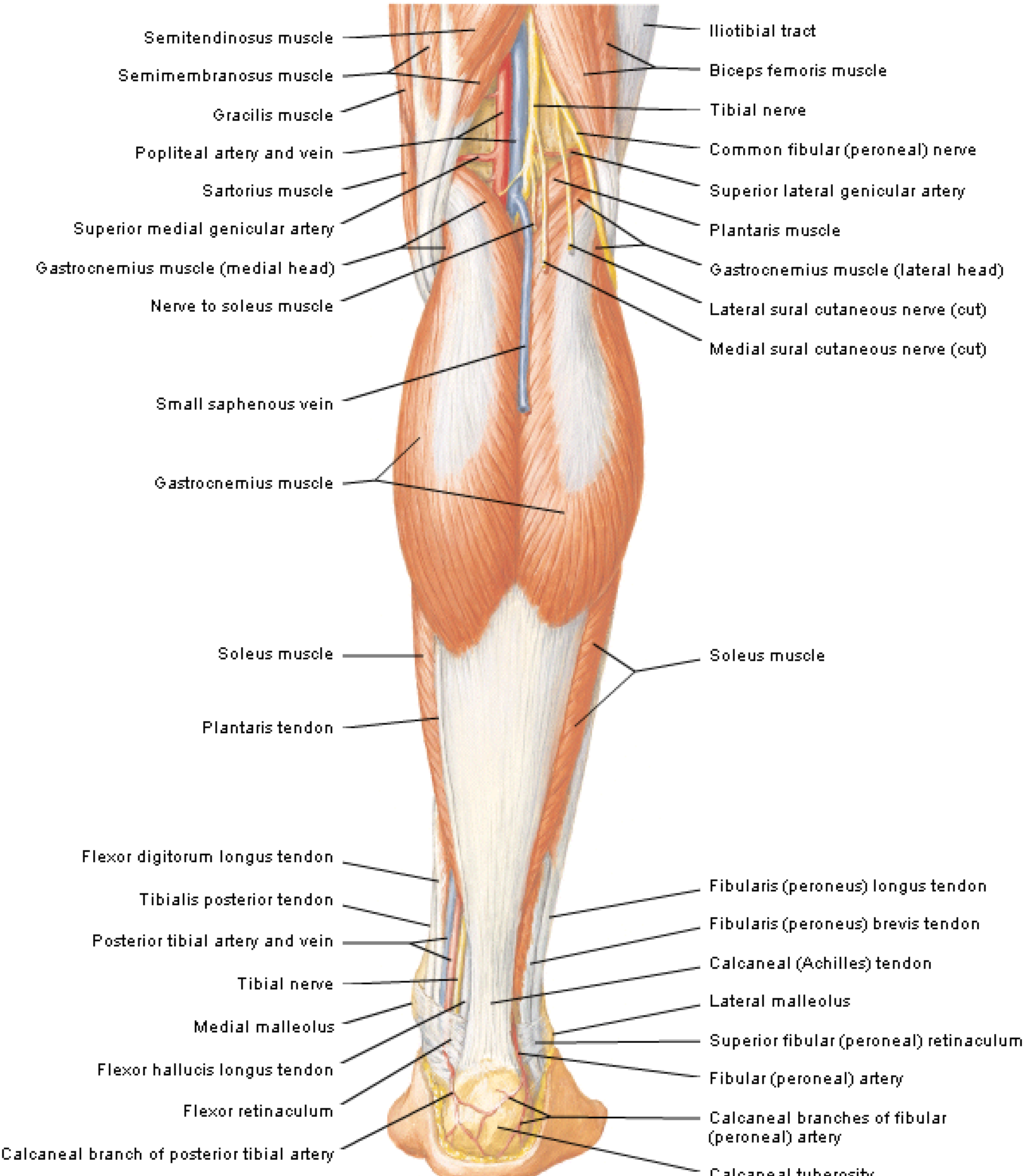


Infrahyoid and Suprahyoid Muscles



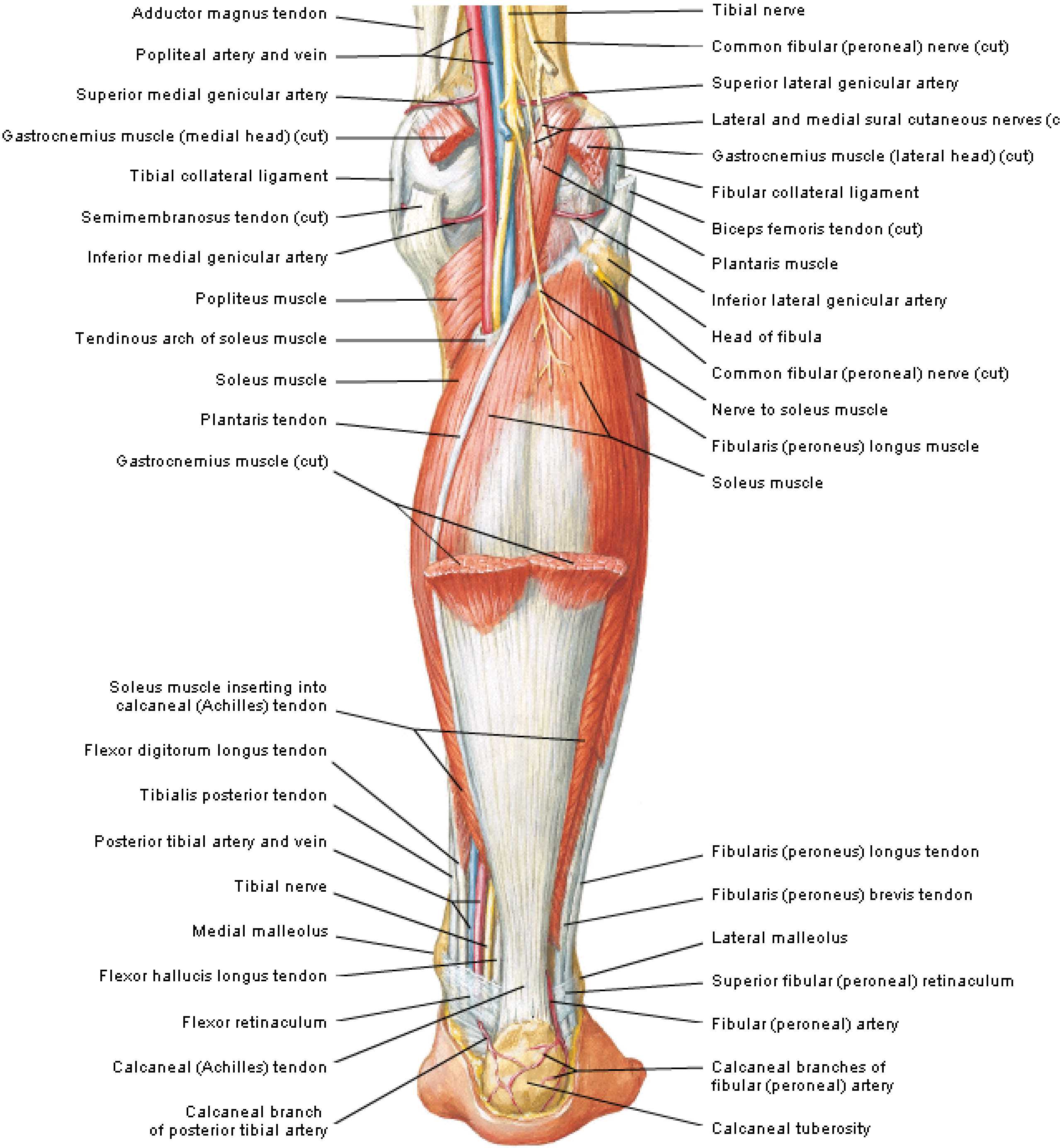
Muscles of Leg (Superficial Dissection)

Posterior View



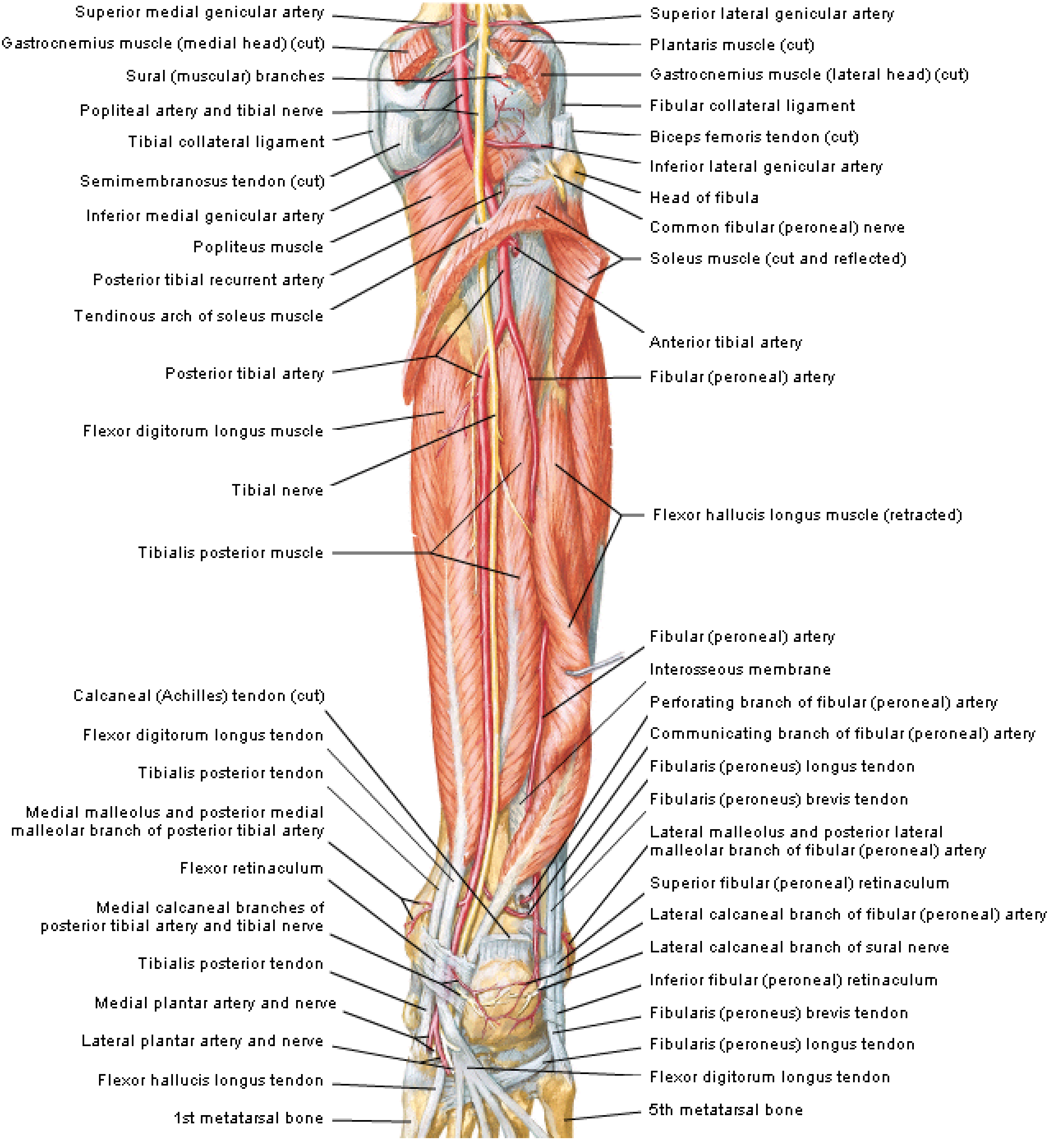
Muscles of Leg (Intermediate Dissection)

Posterior View



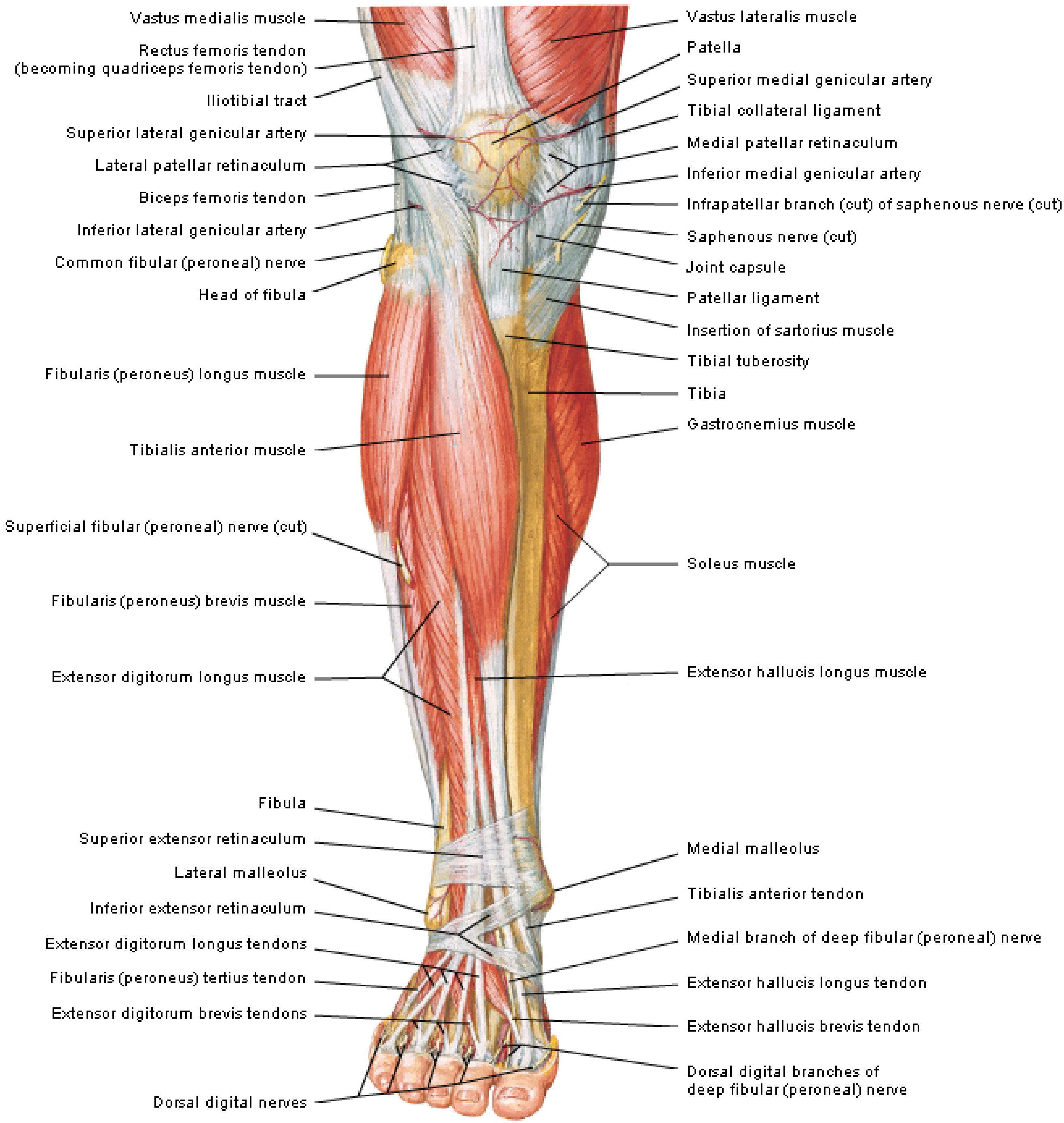
Muscles of Leg (Deep Dissection)

Posterior View

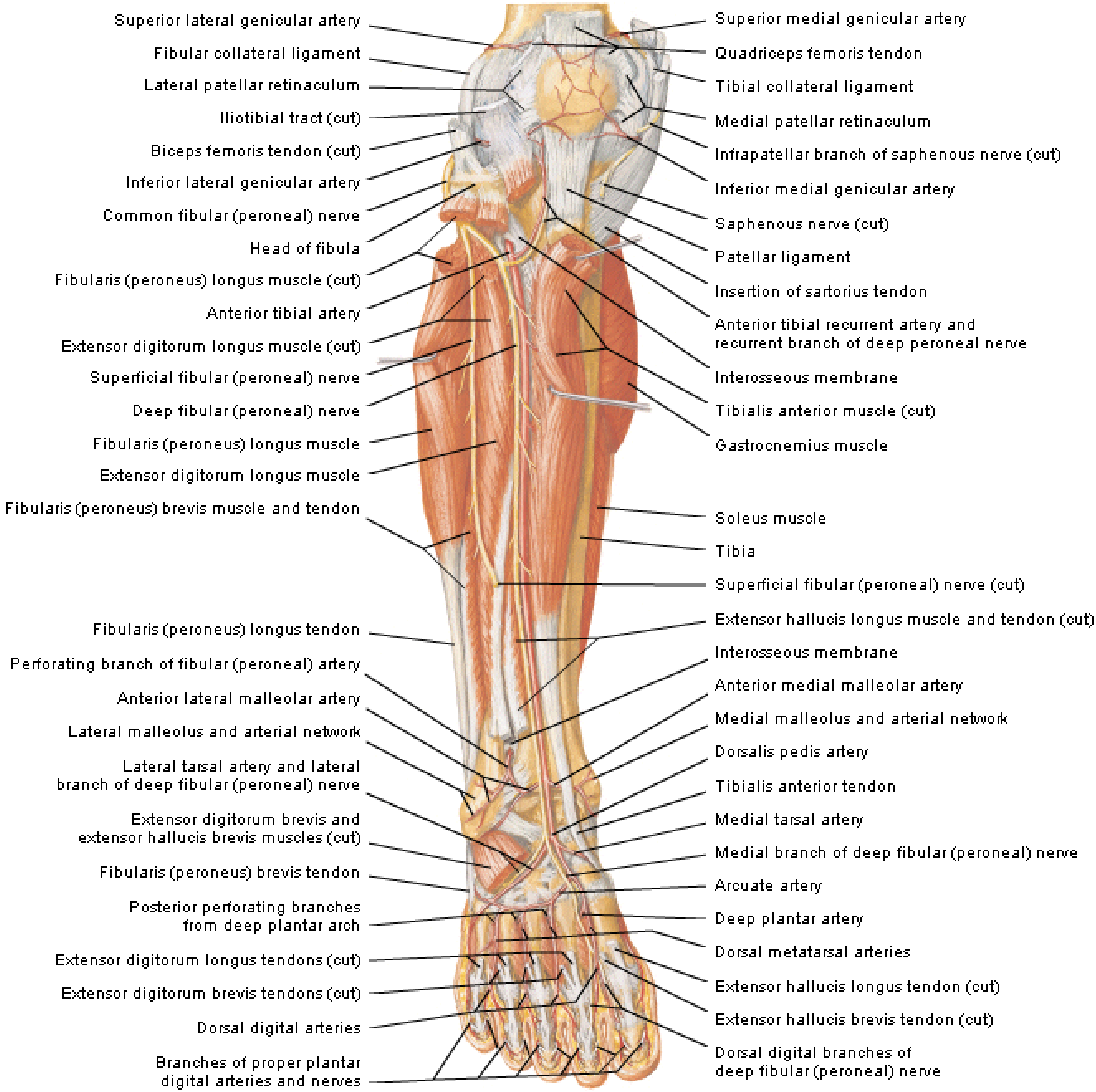


Muscles of Leg (Superficial Dissection)

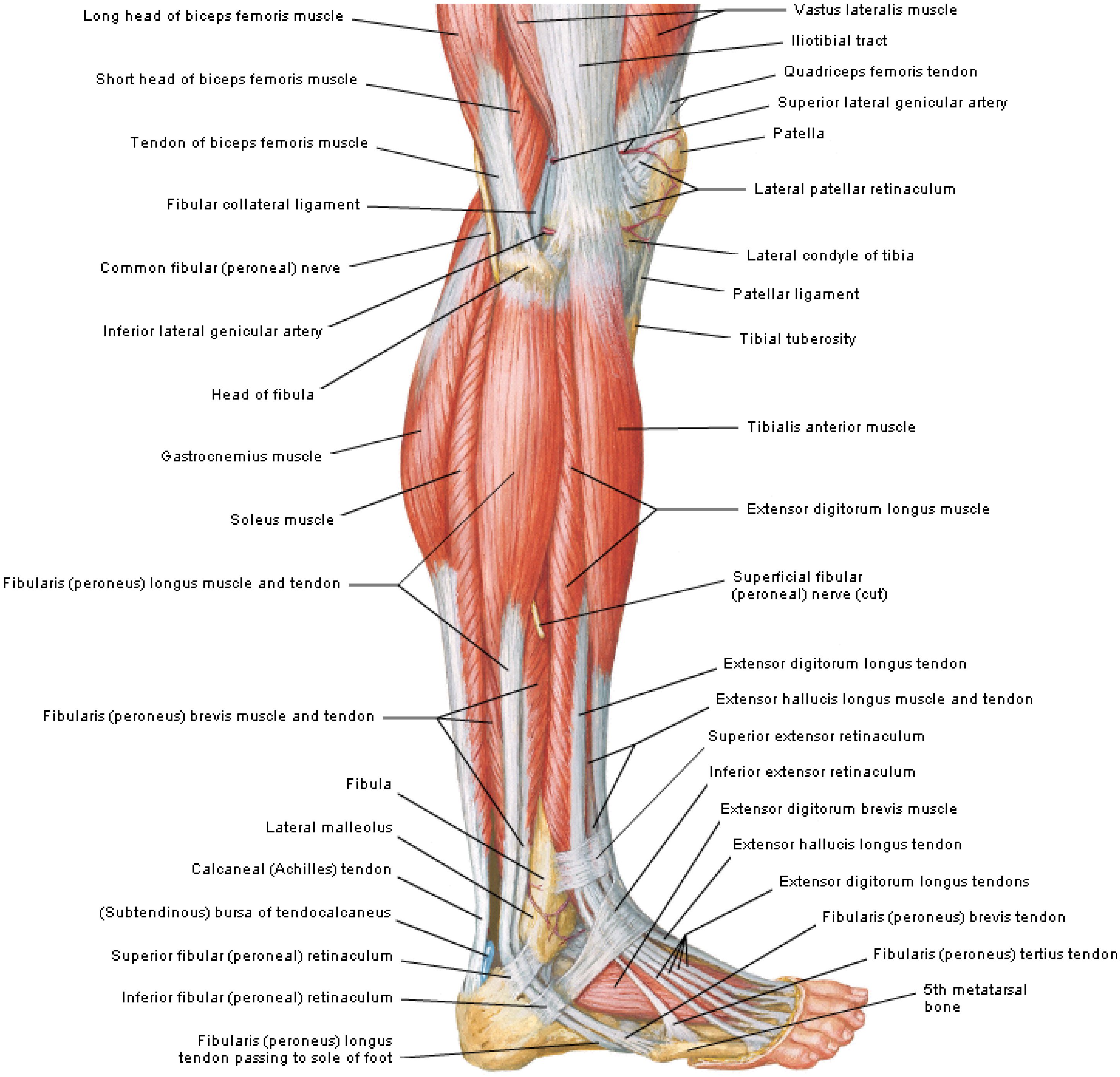
Anterior View



Muscles of Leg (Deep Dissection)
Anterior View

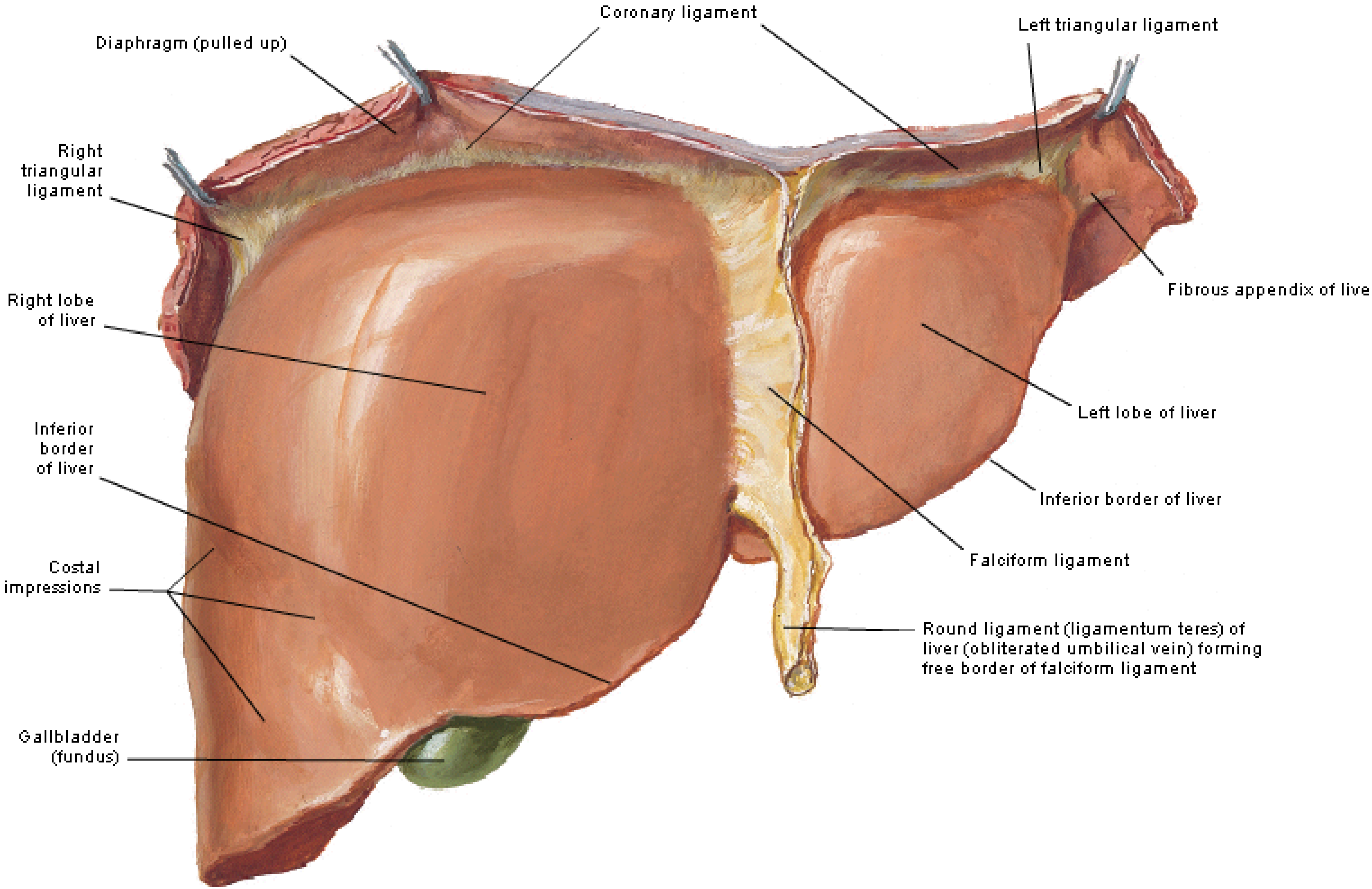


Muscles of Leg
Lateral View



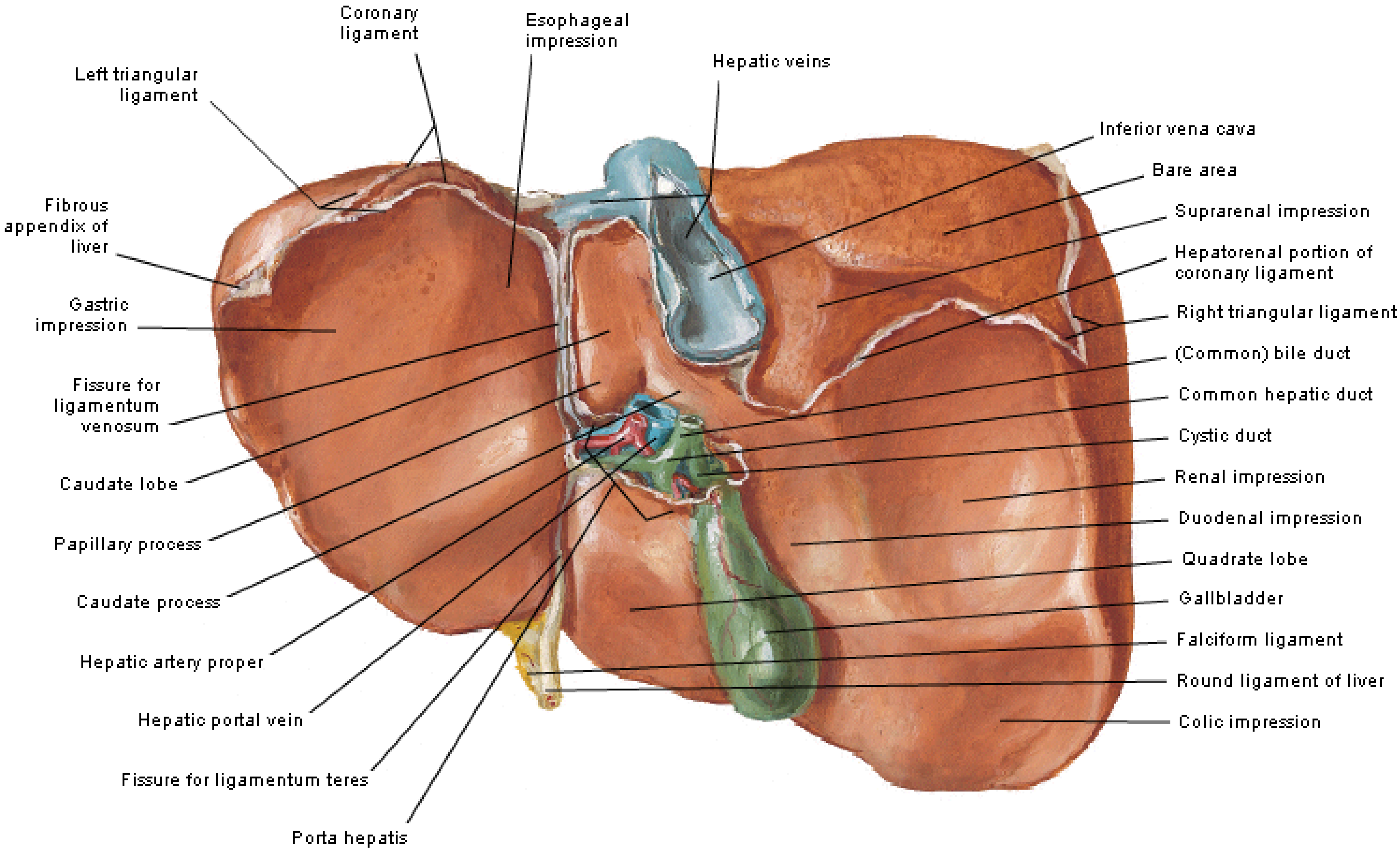
Surfaces and Bed of Liver

Anterior View



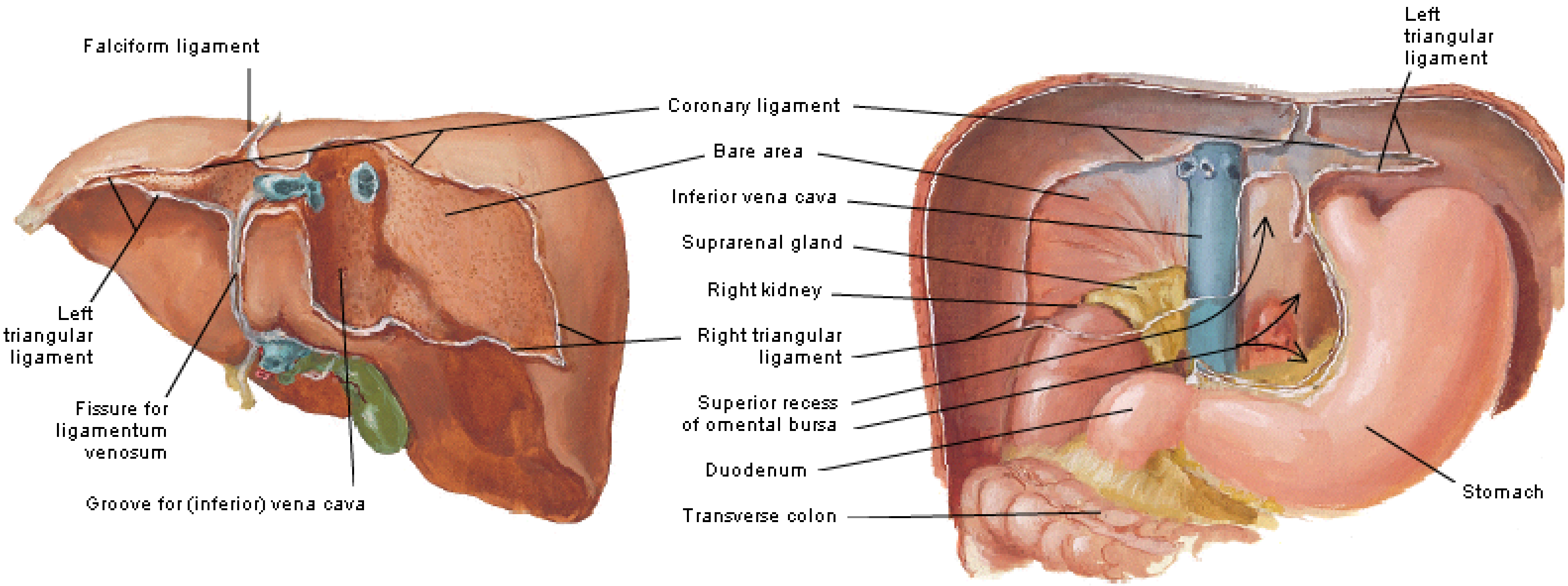
Surfaces and Bed of Liver

Visceral Surface



Surfaces and Bed of Liver

Posterior View and Bed of Liver



Liver In Situ

